**FIG. 1**

FIG. 2

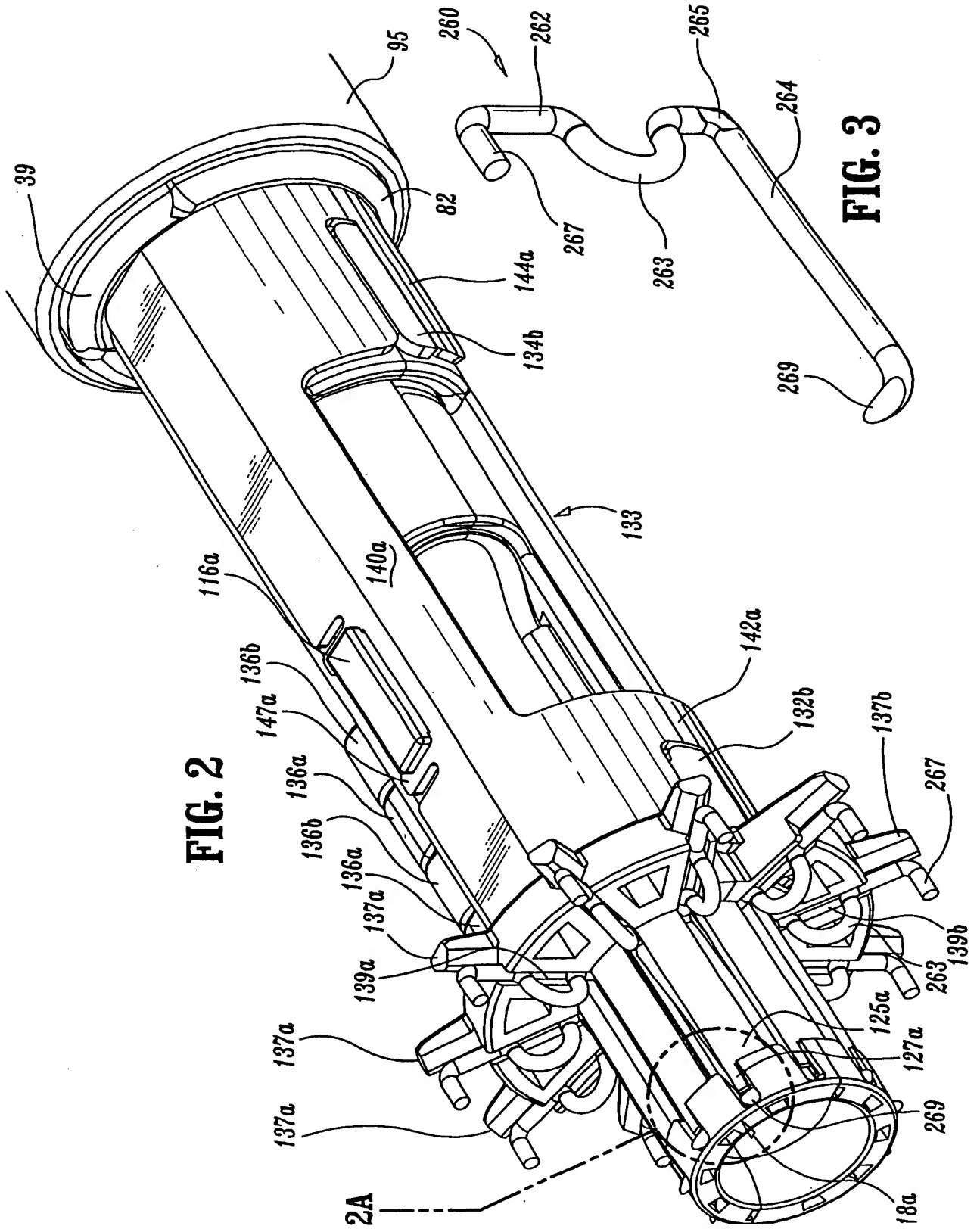

FIG. 3

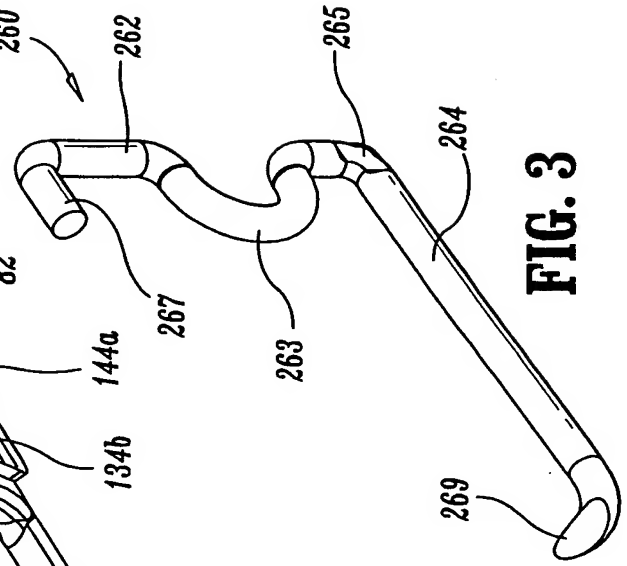

FIG. 2A

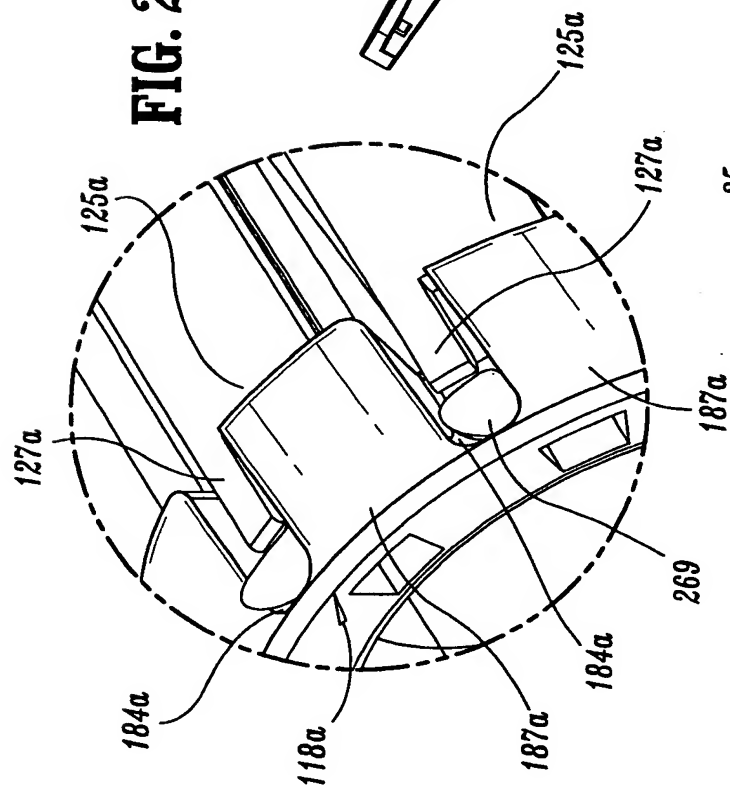

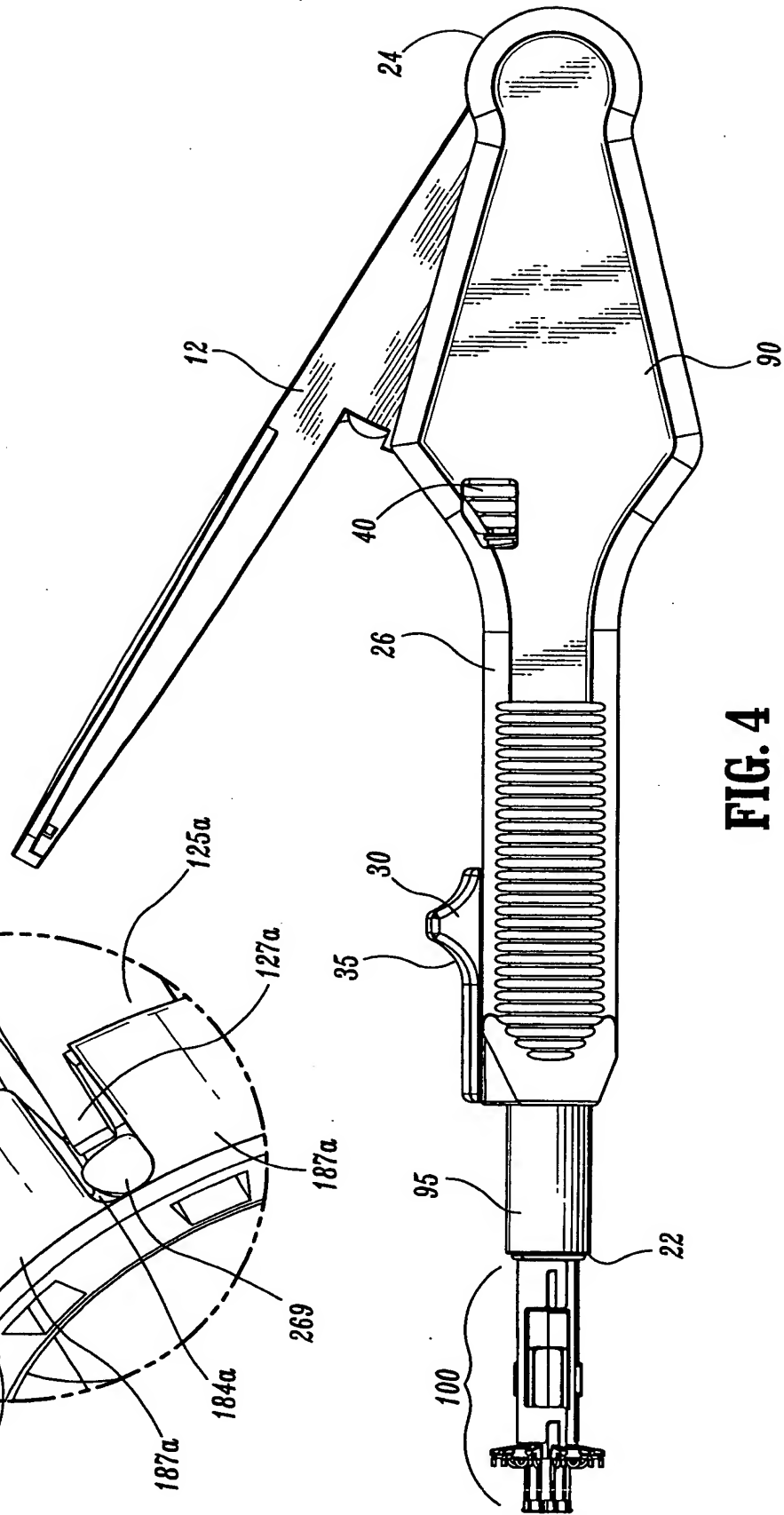

FIG. 4

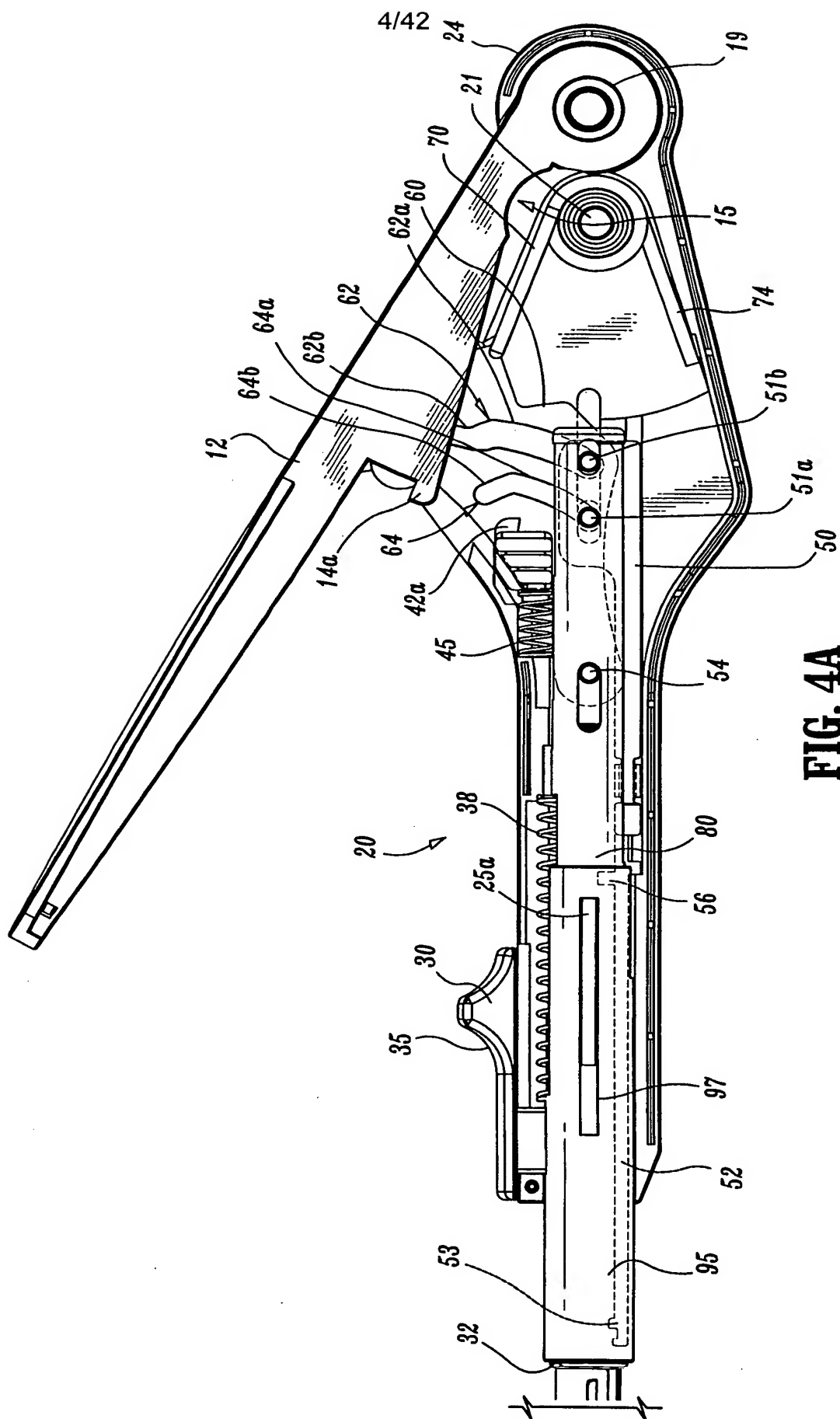

FIG. 4A

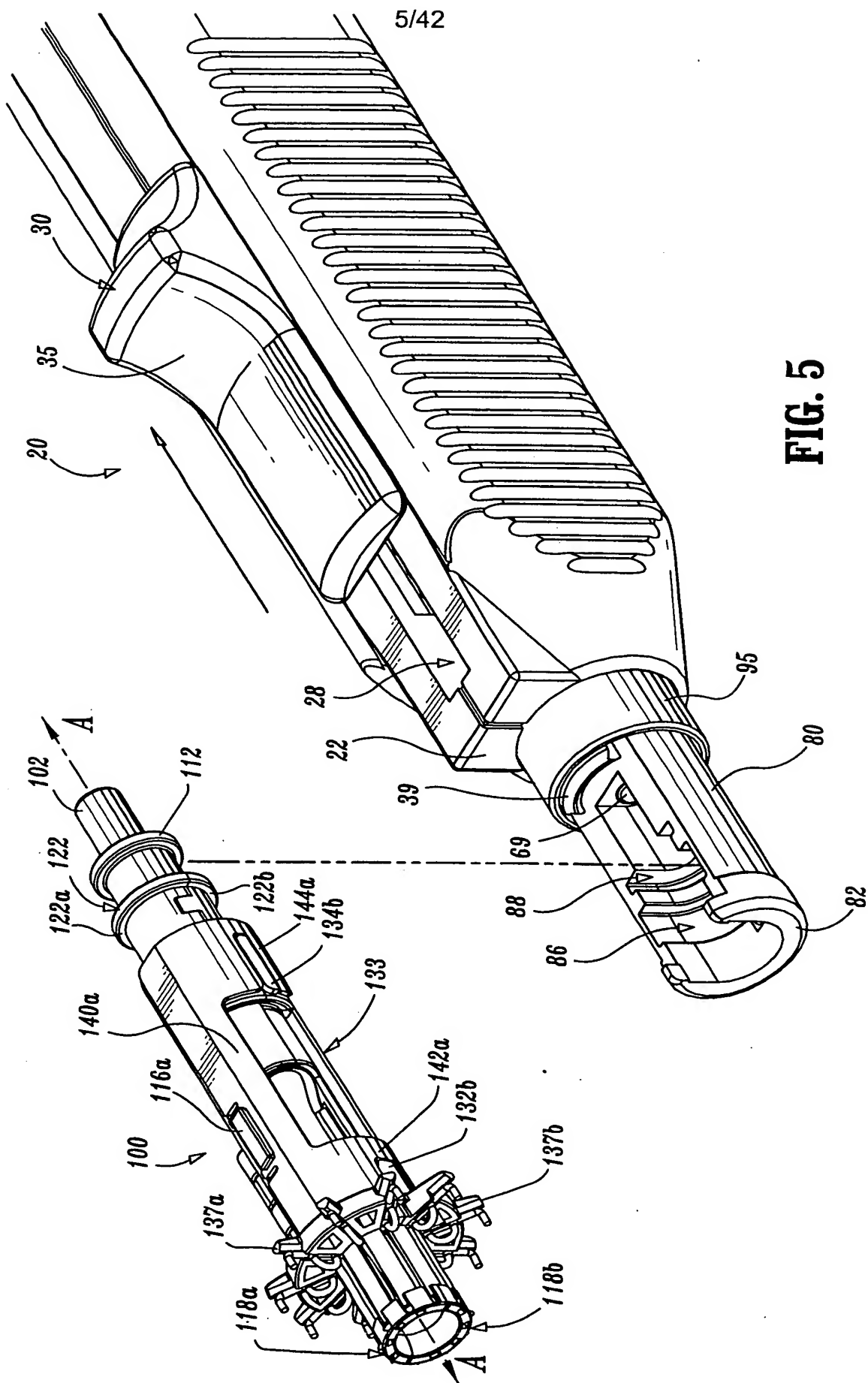

FIG. 5

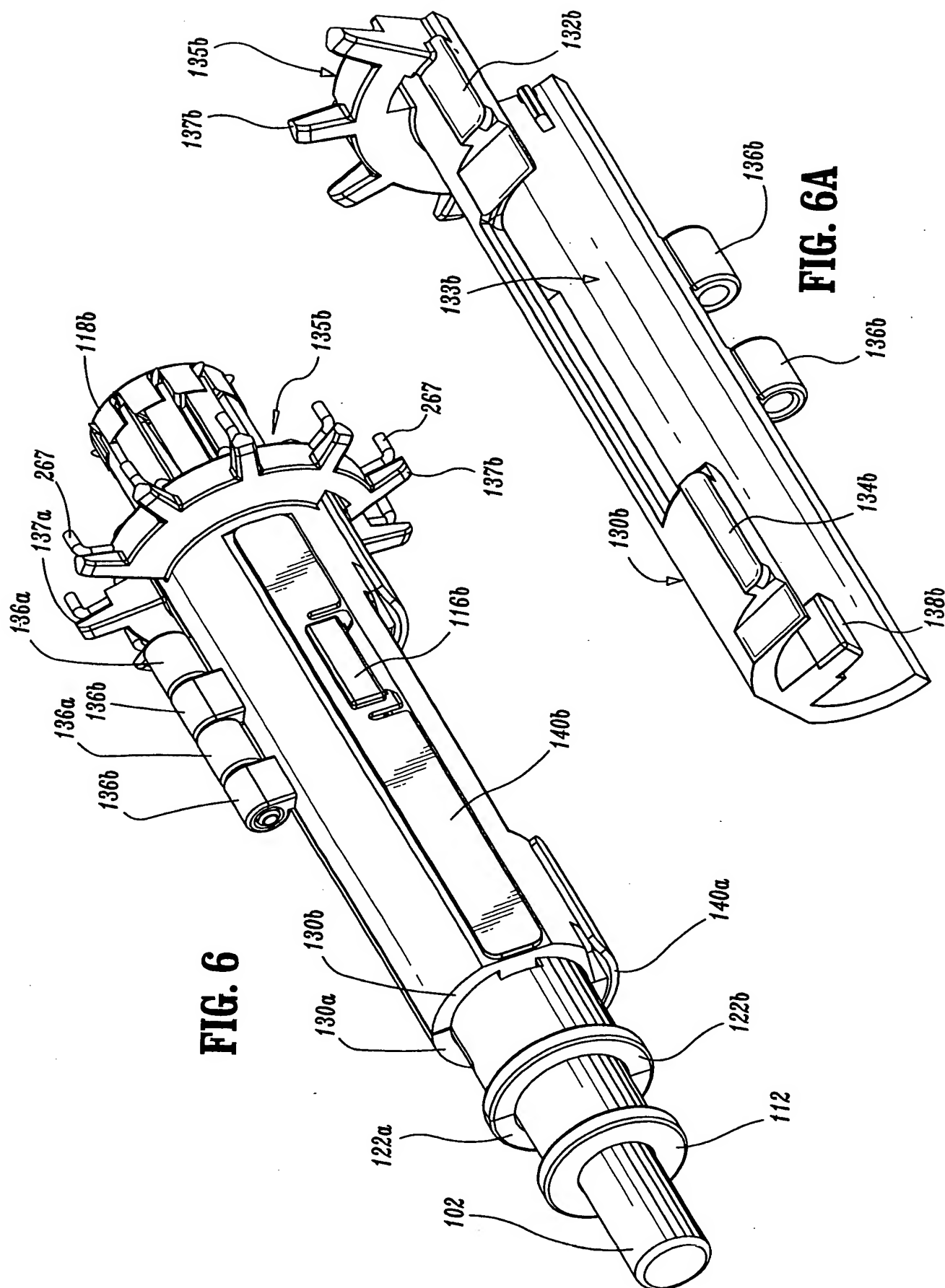

FIG. 6A



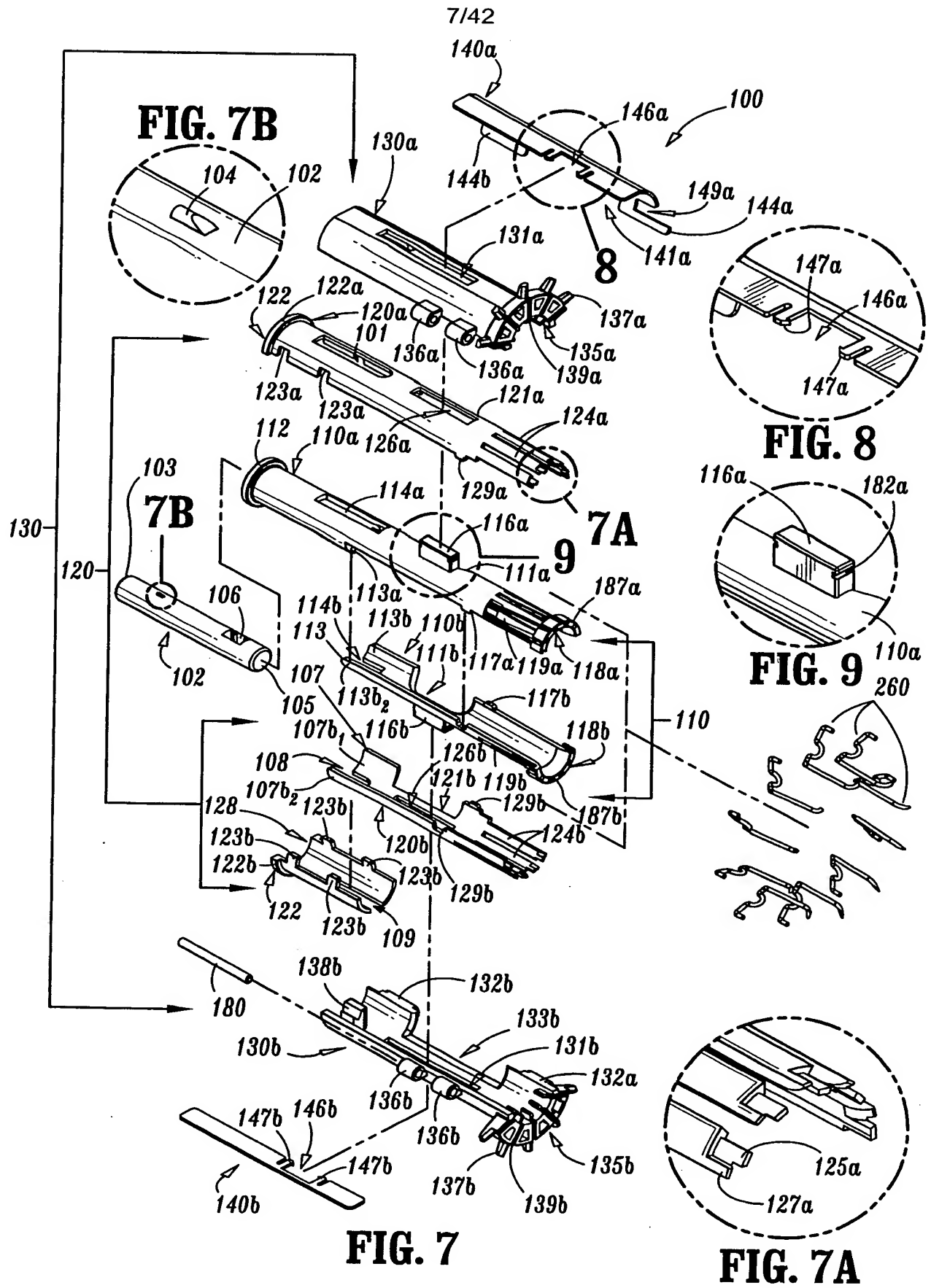

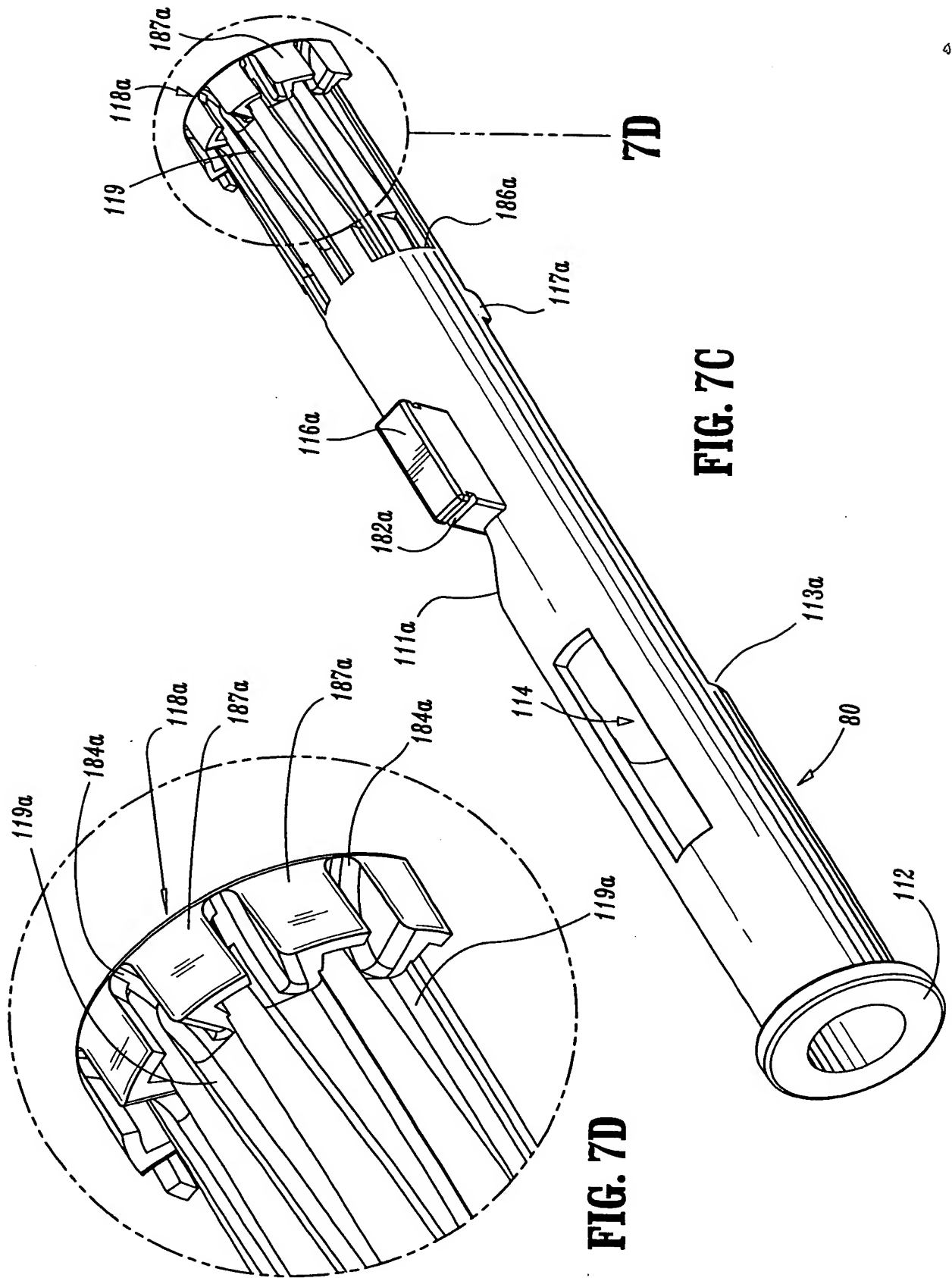

FIG. 7C

FIG. 7D

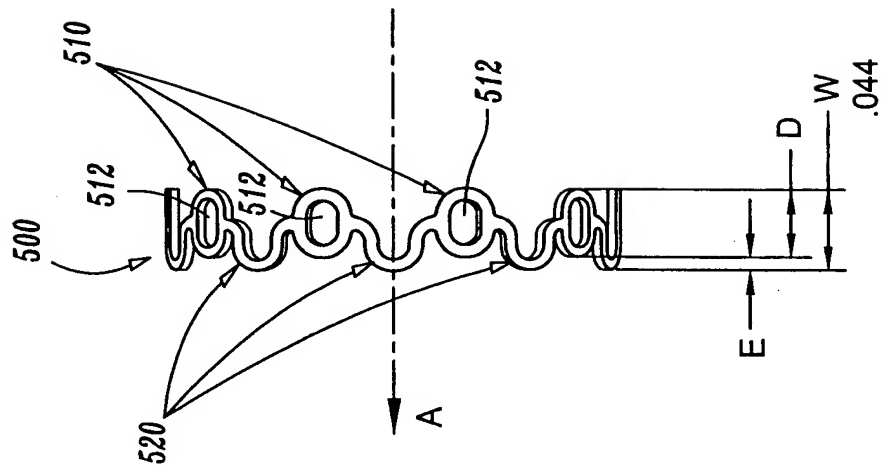

FIG. 7E



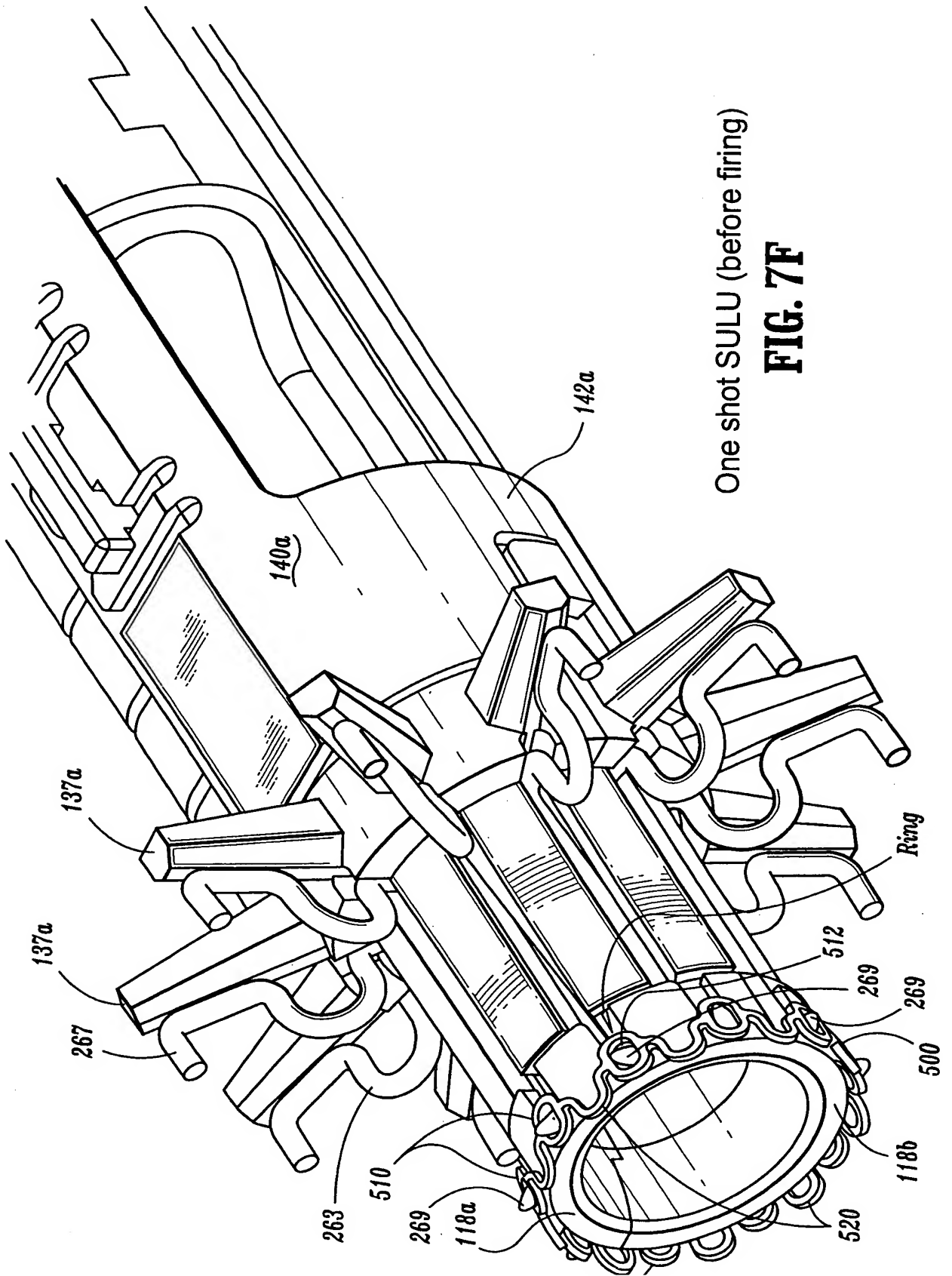

One shot SULU (before firing)

FIG. 7F



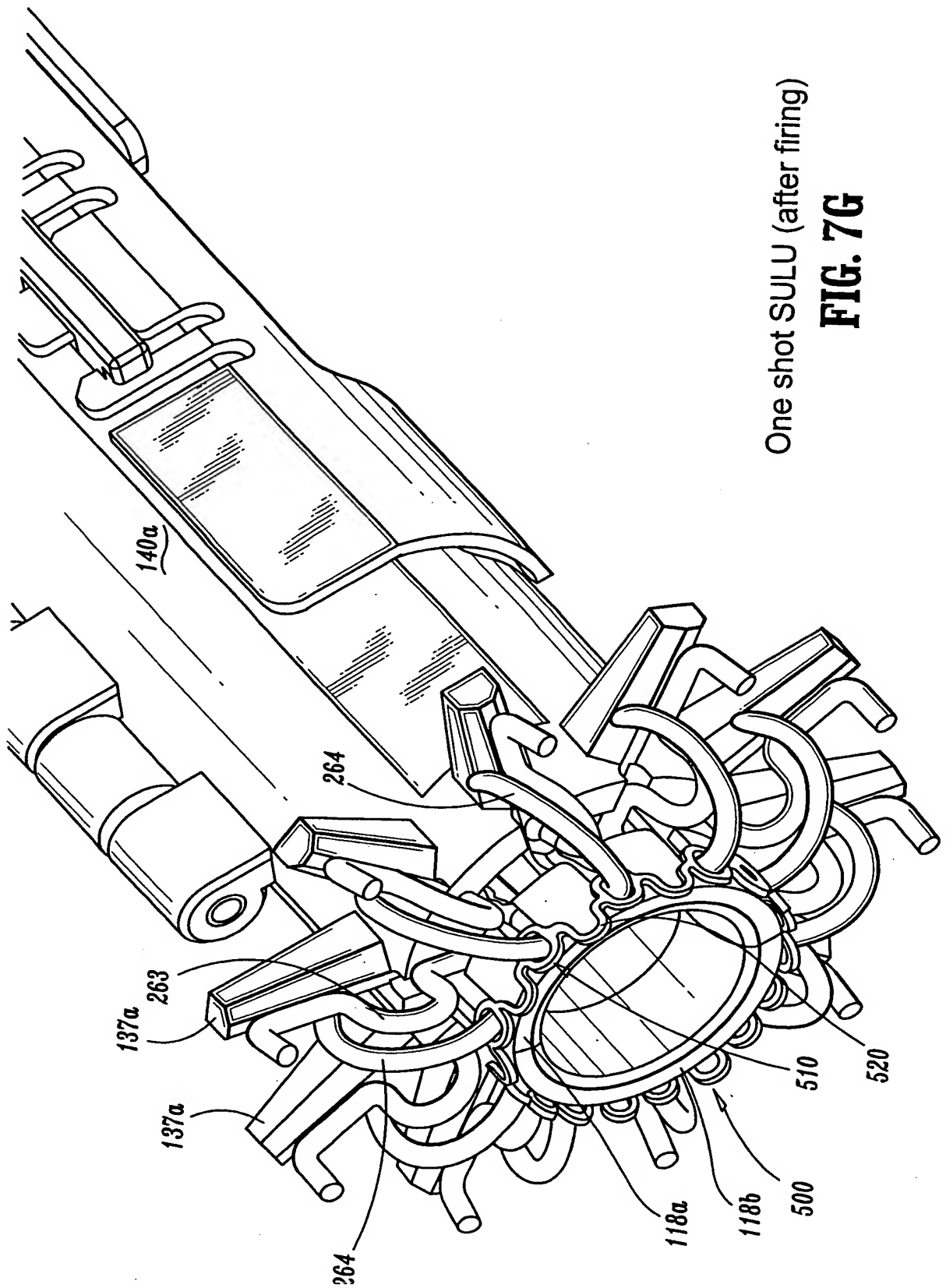

One shot SULU (after firing)

FIG. 7G



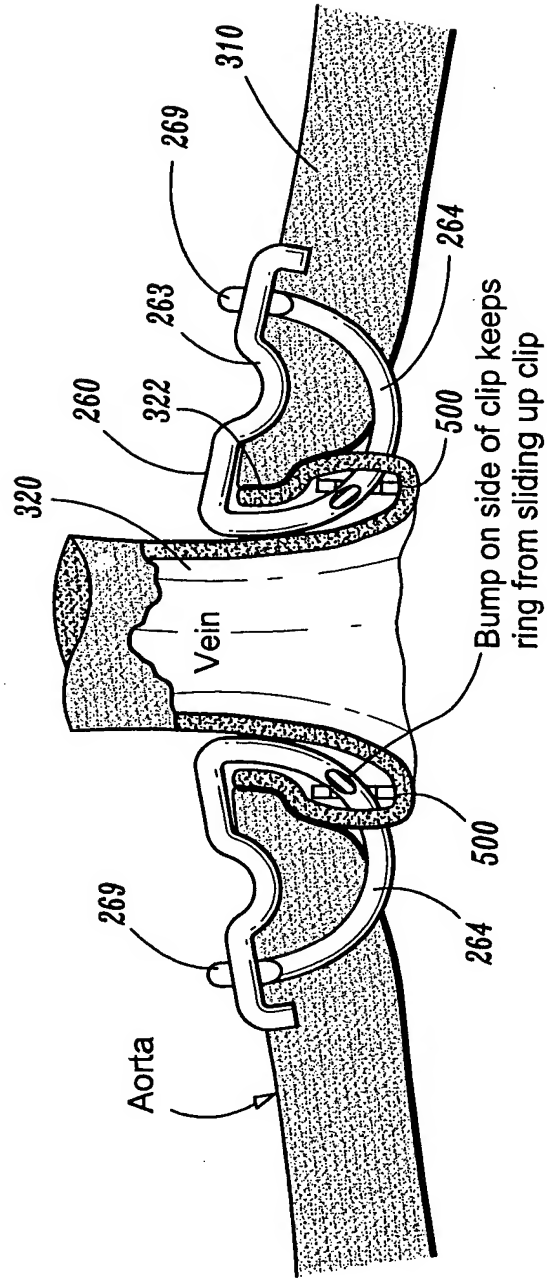

ONE SHOT ANASTOMOSIS
(CROSS SECTION)

FIG. 7H



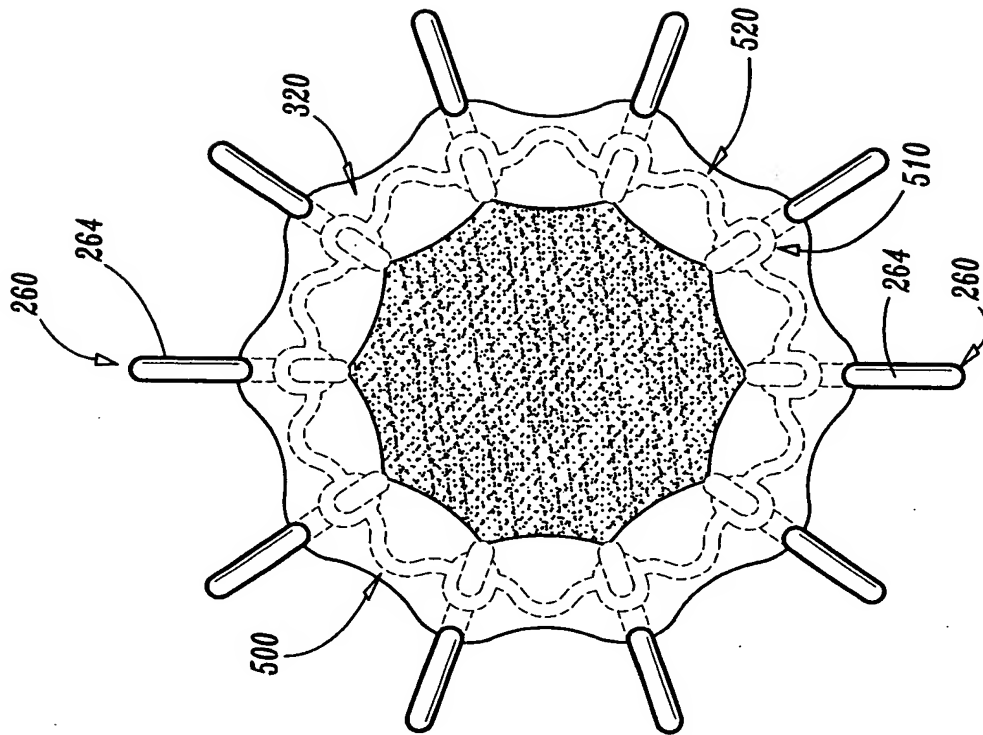

Inside view of one shot
Anastomosis with ring

FIG. 71

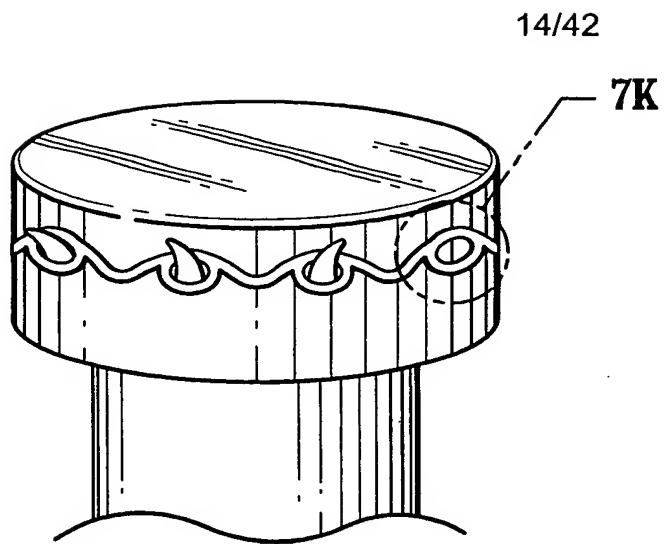

FIG. 7J

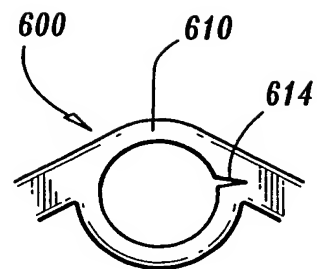

FIG. 7K

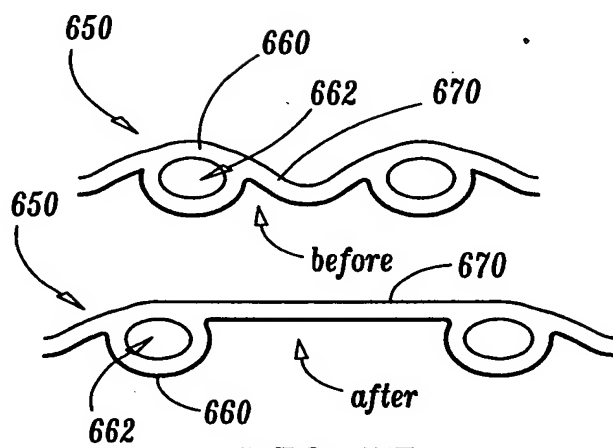

FIG. 7L



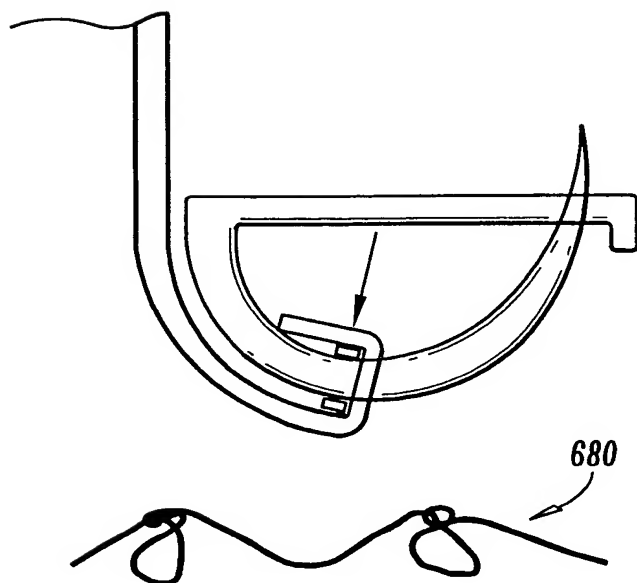

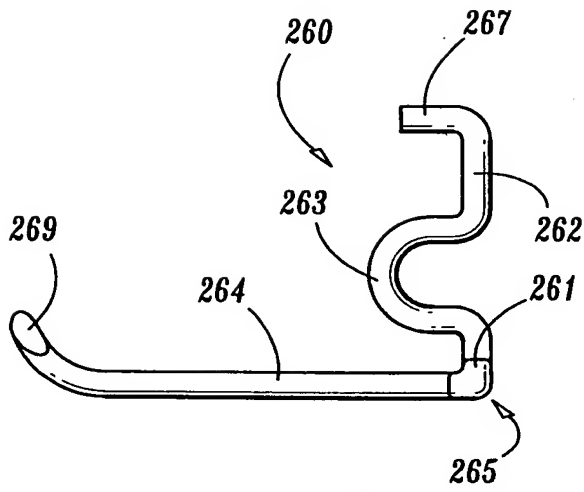

FIG. 7N

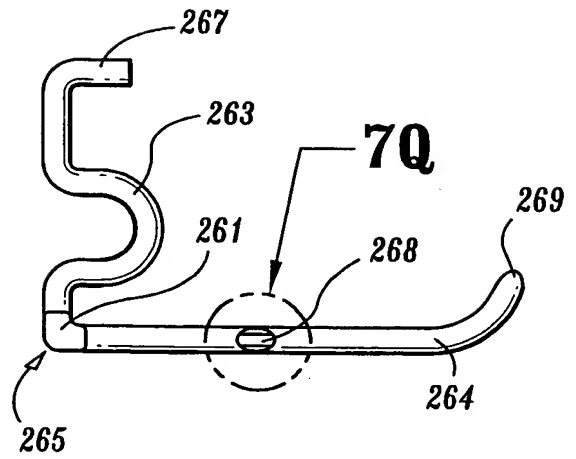

FIG. 7O

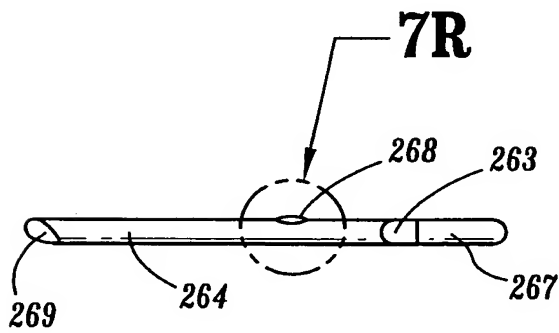

FIG. 7P

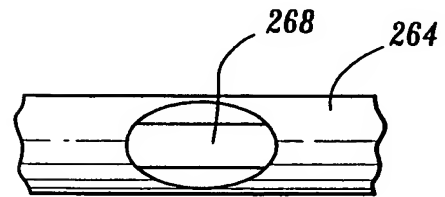

FIG. 7Q

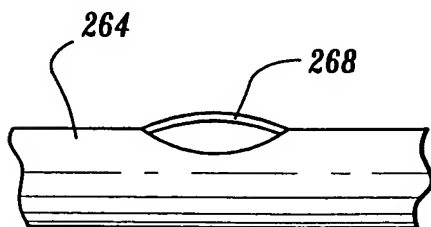

FIG. 7R

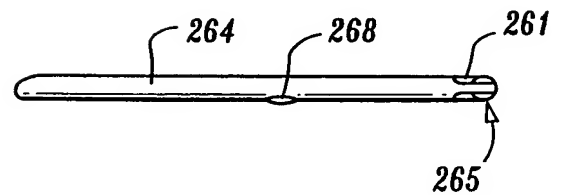

FIG. 7S

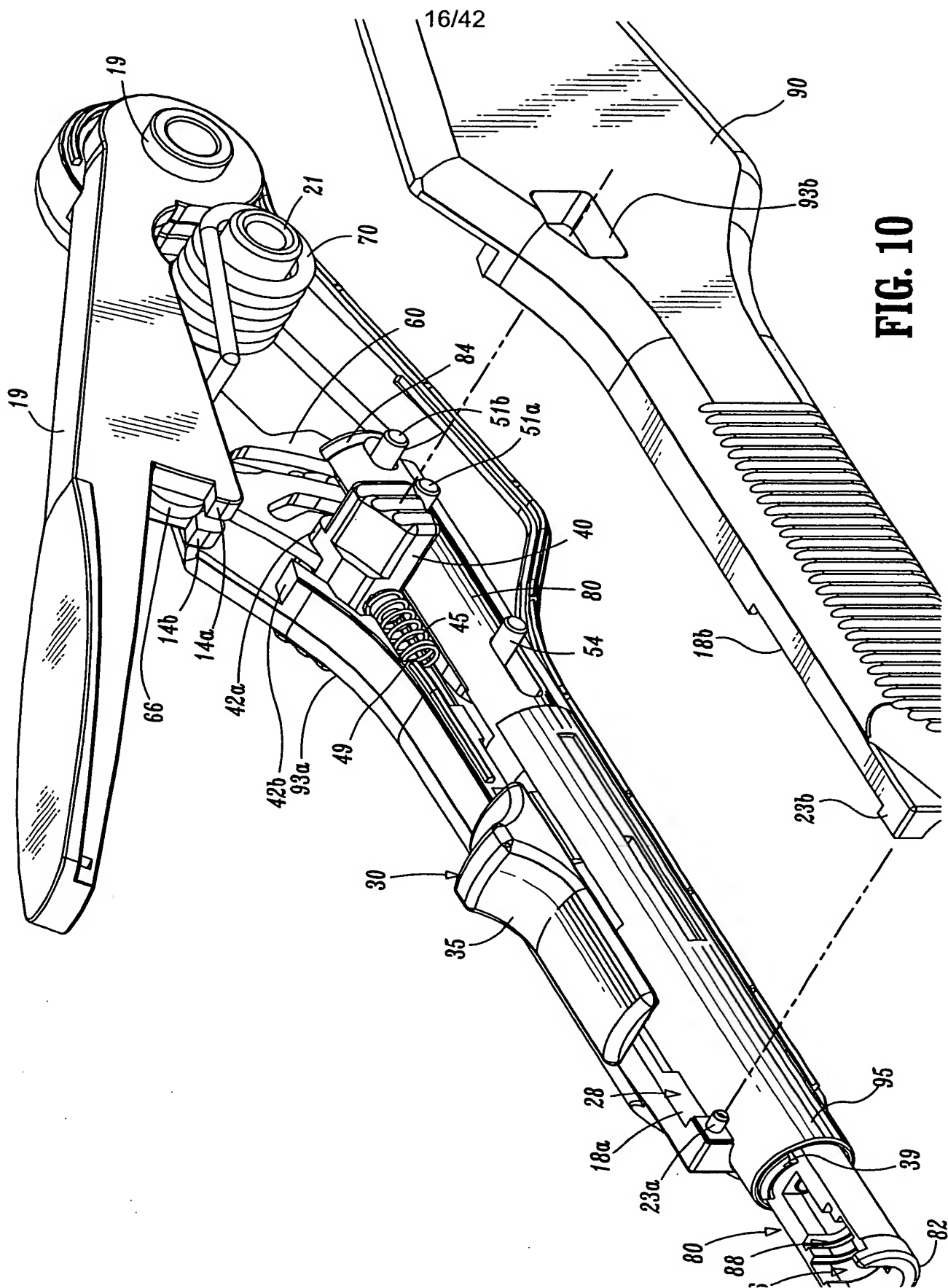

FIG. 10

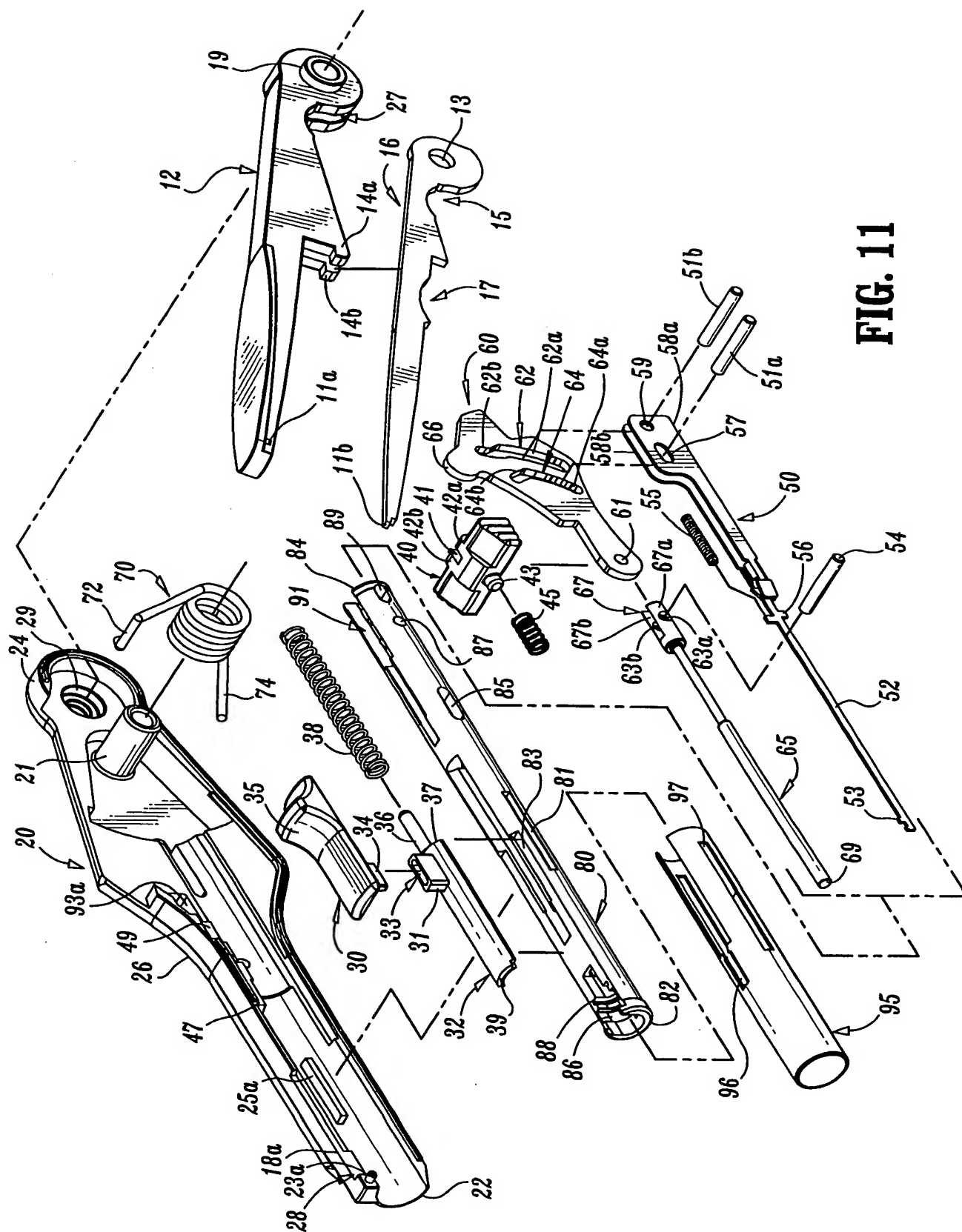

FIG. 11





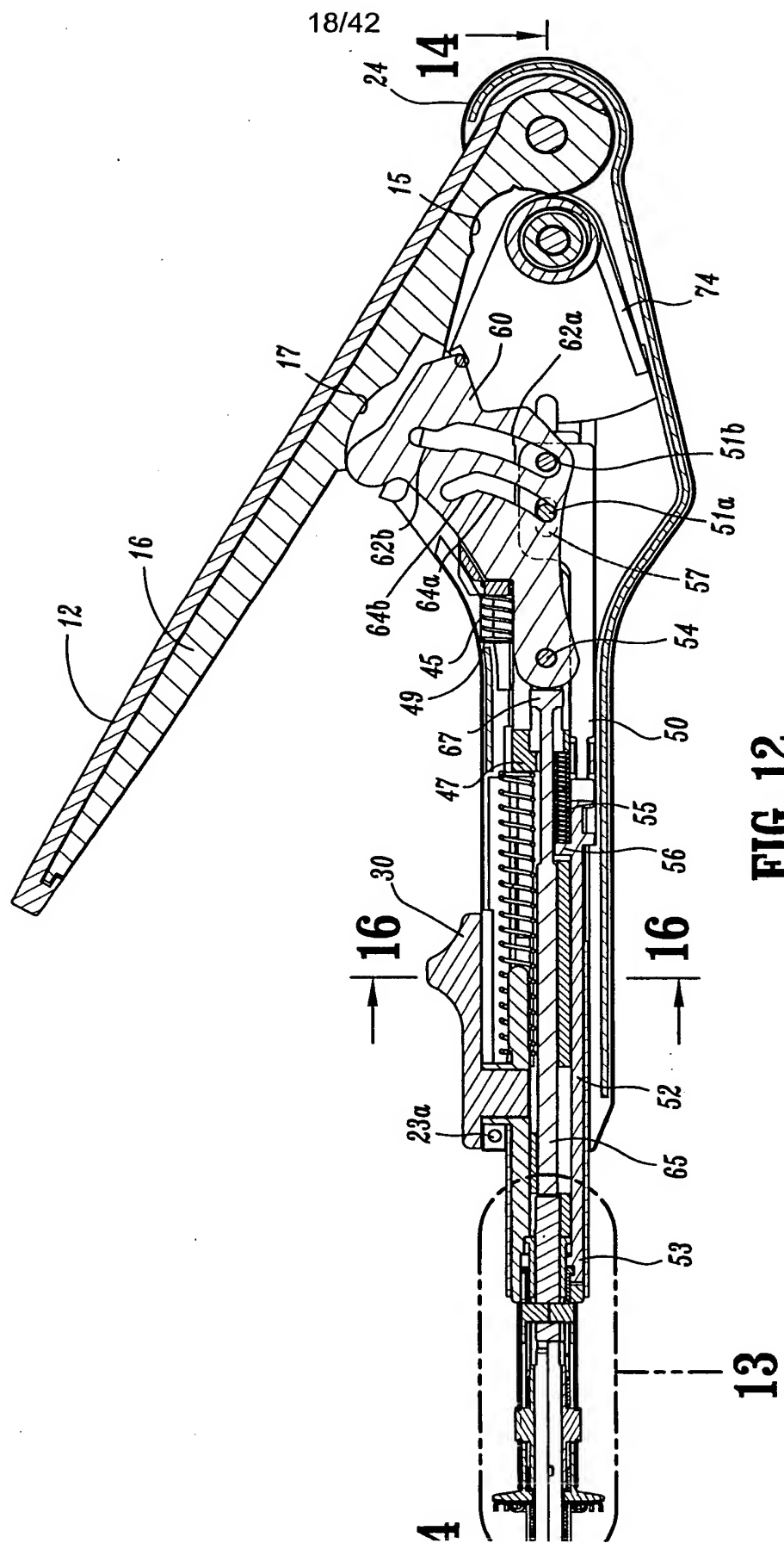

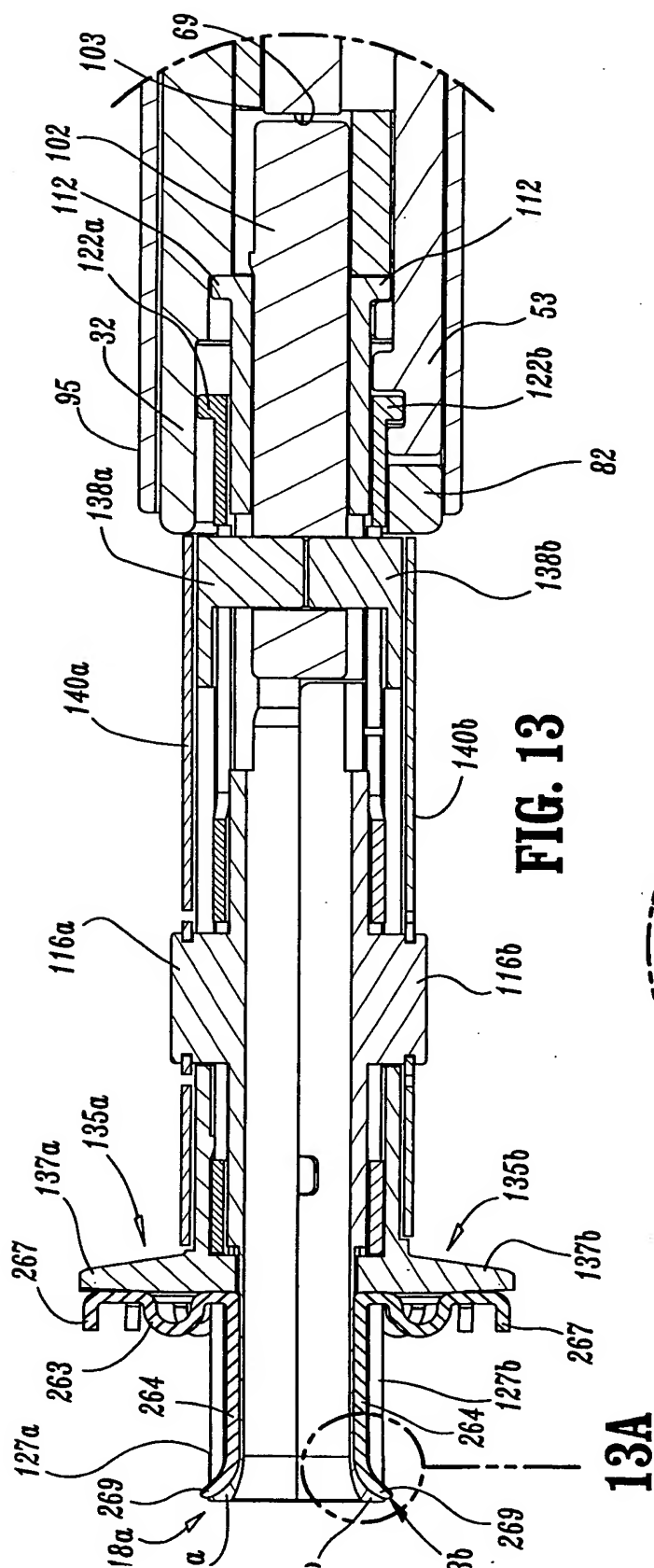

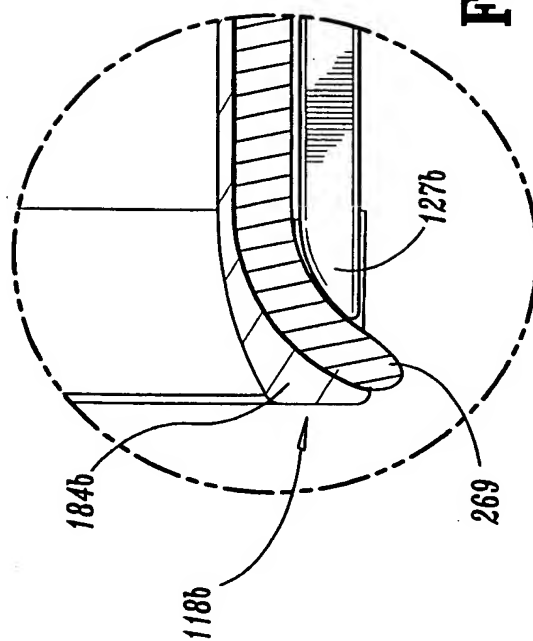

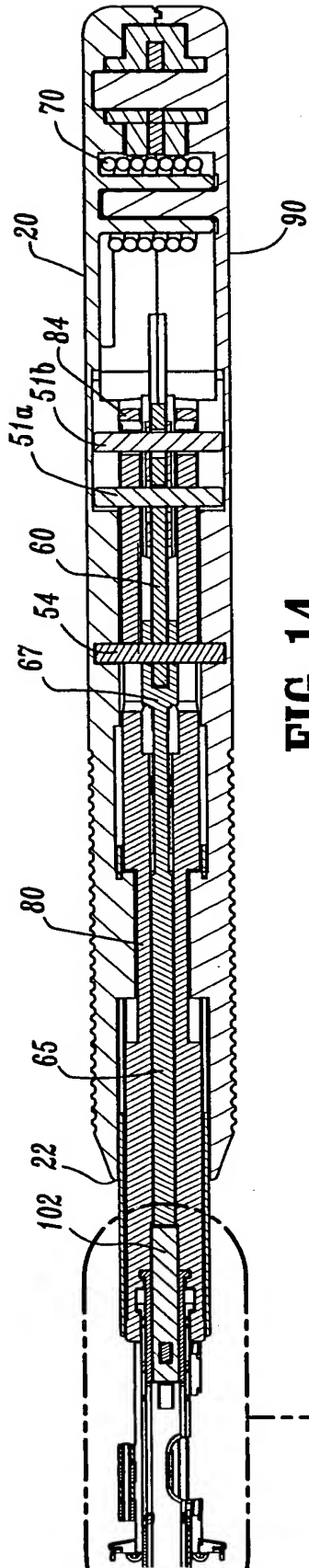

FIG. 14

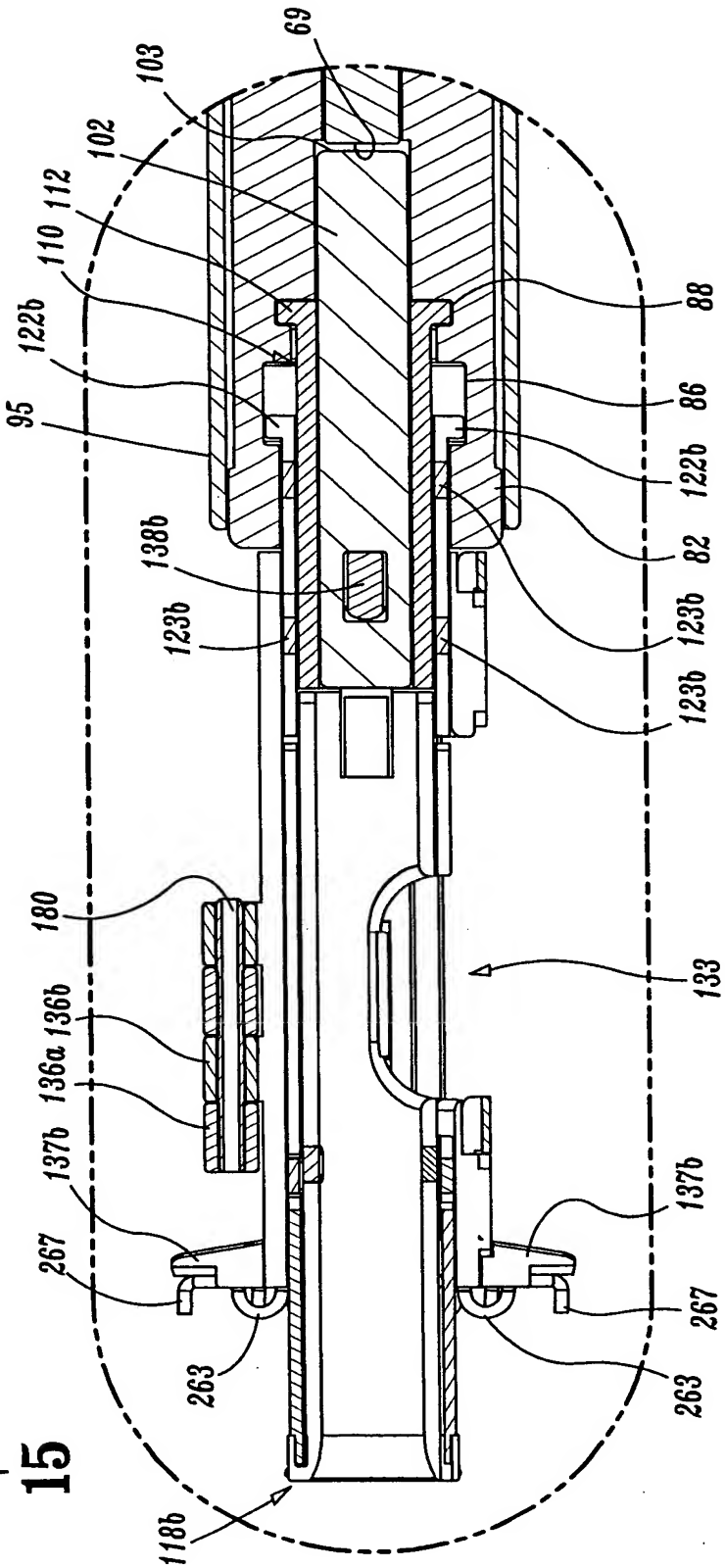

FIG. 15

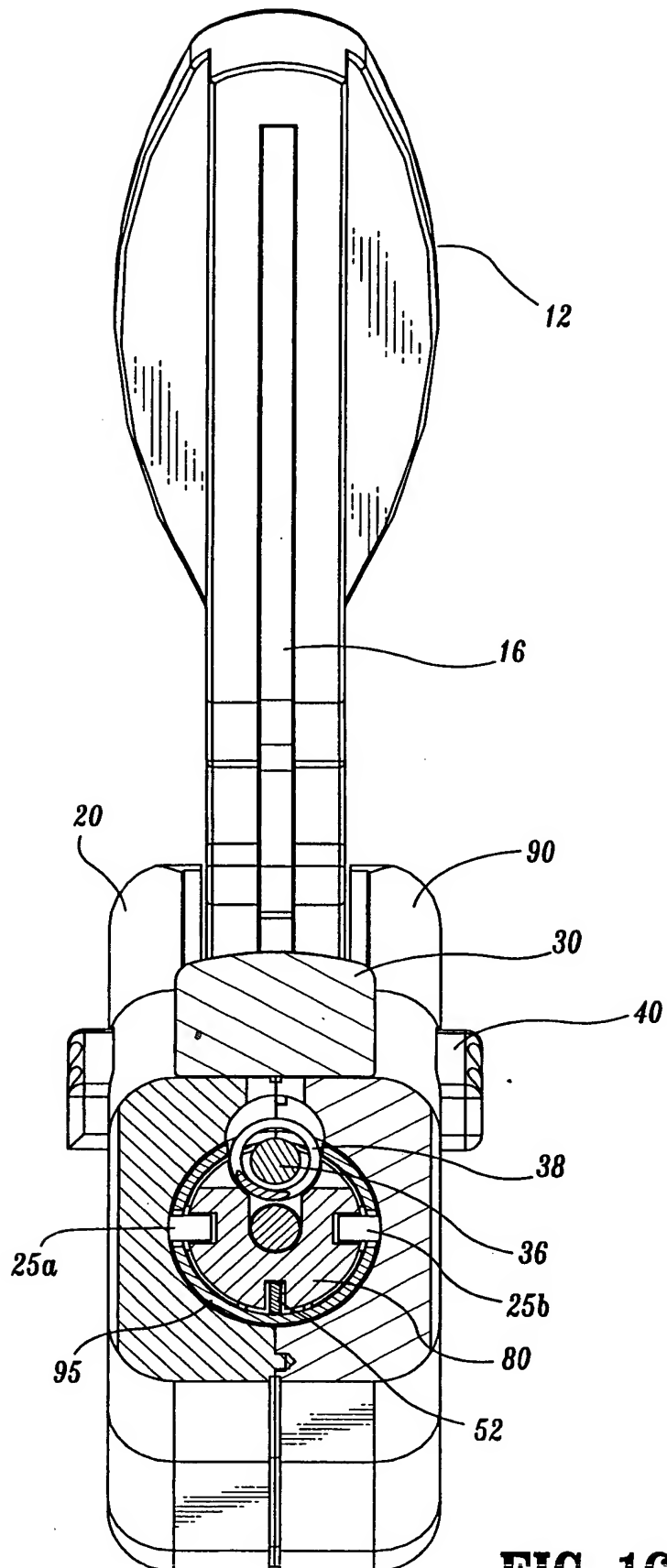

FIG. 1C



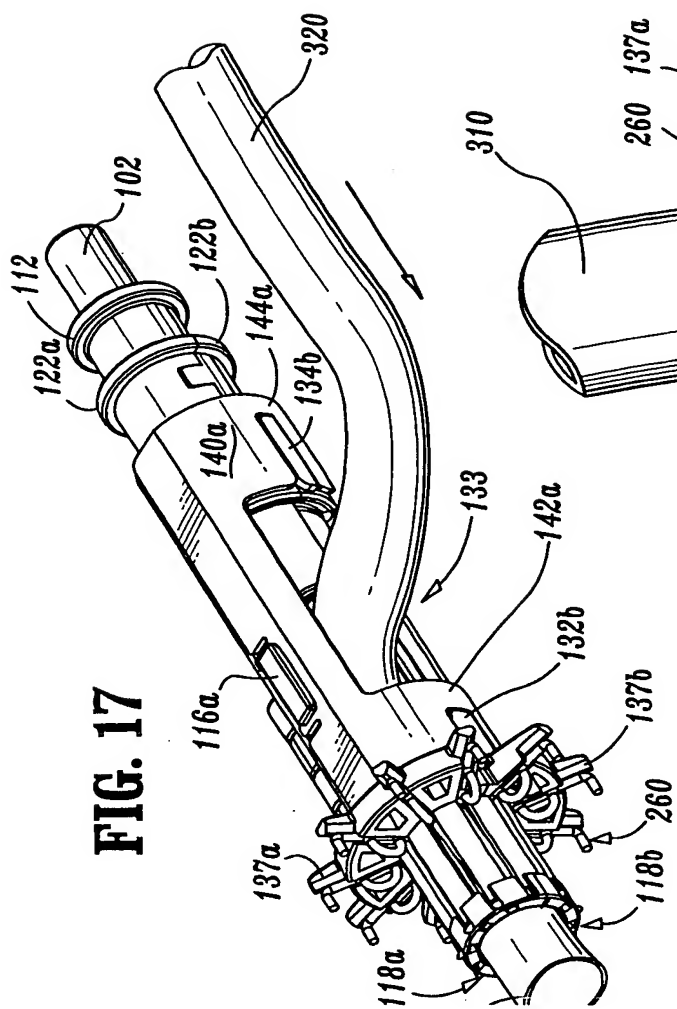

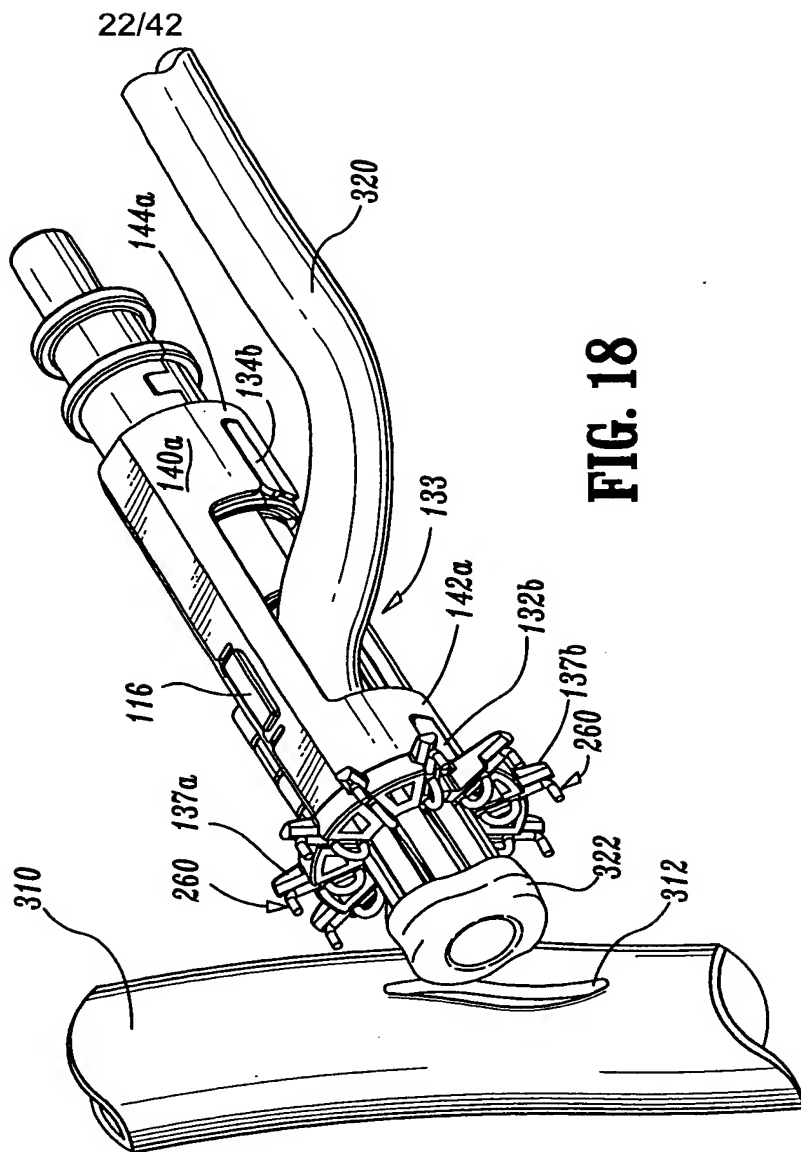

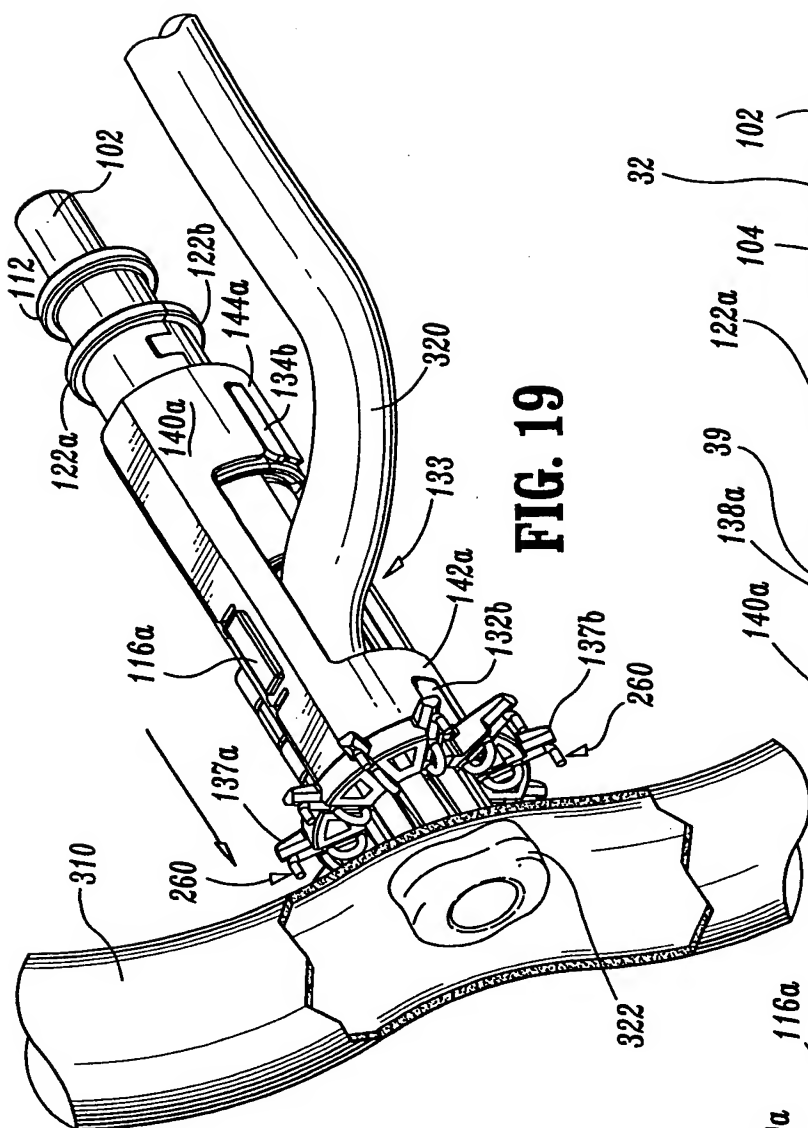

FIG. 19

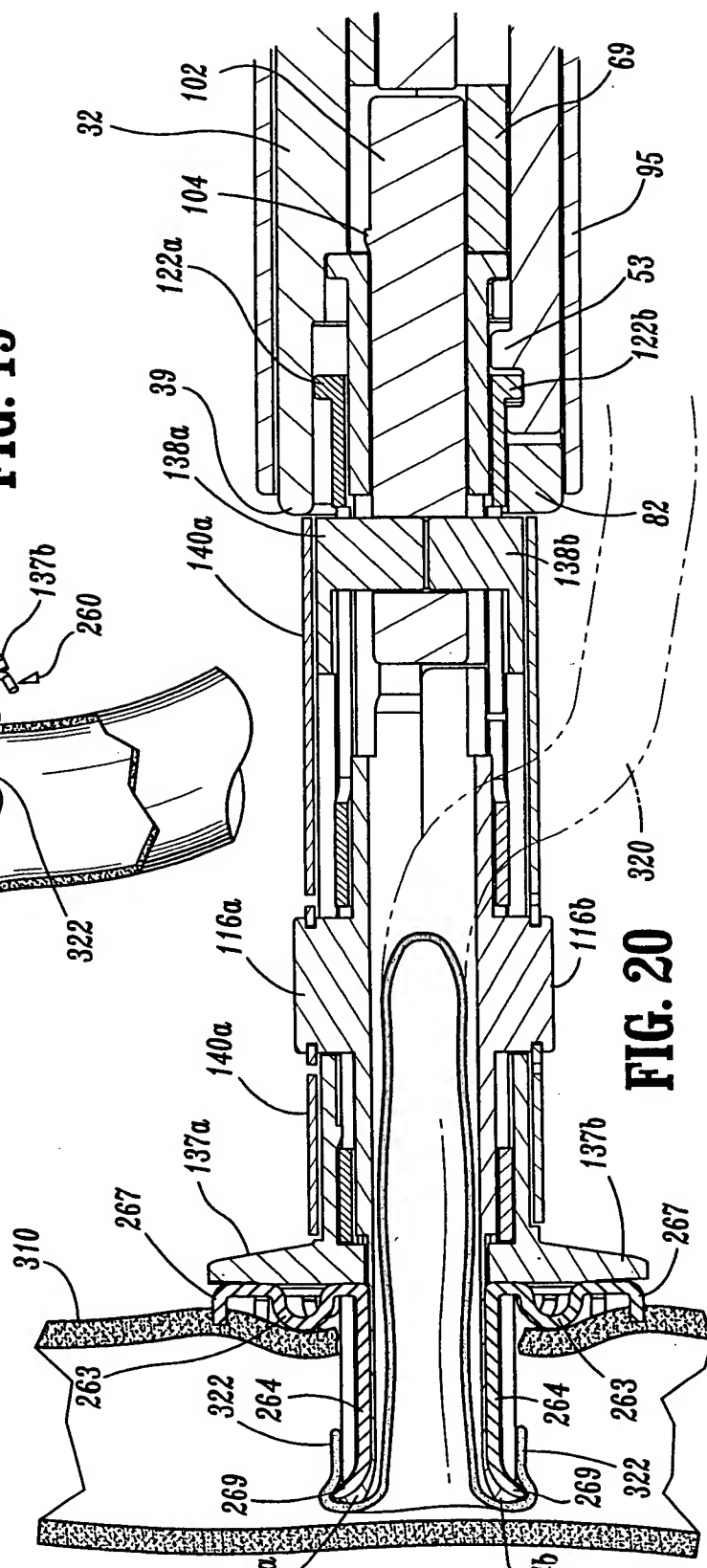

FIG. 20

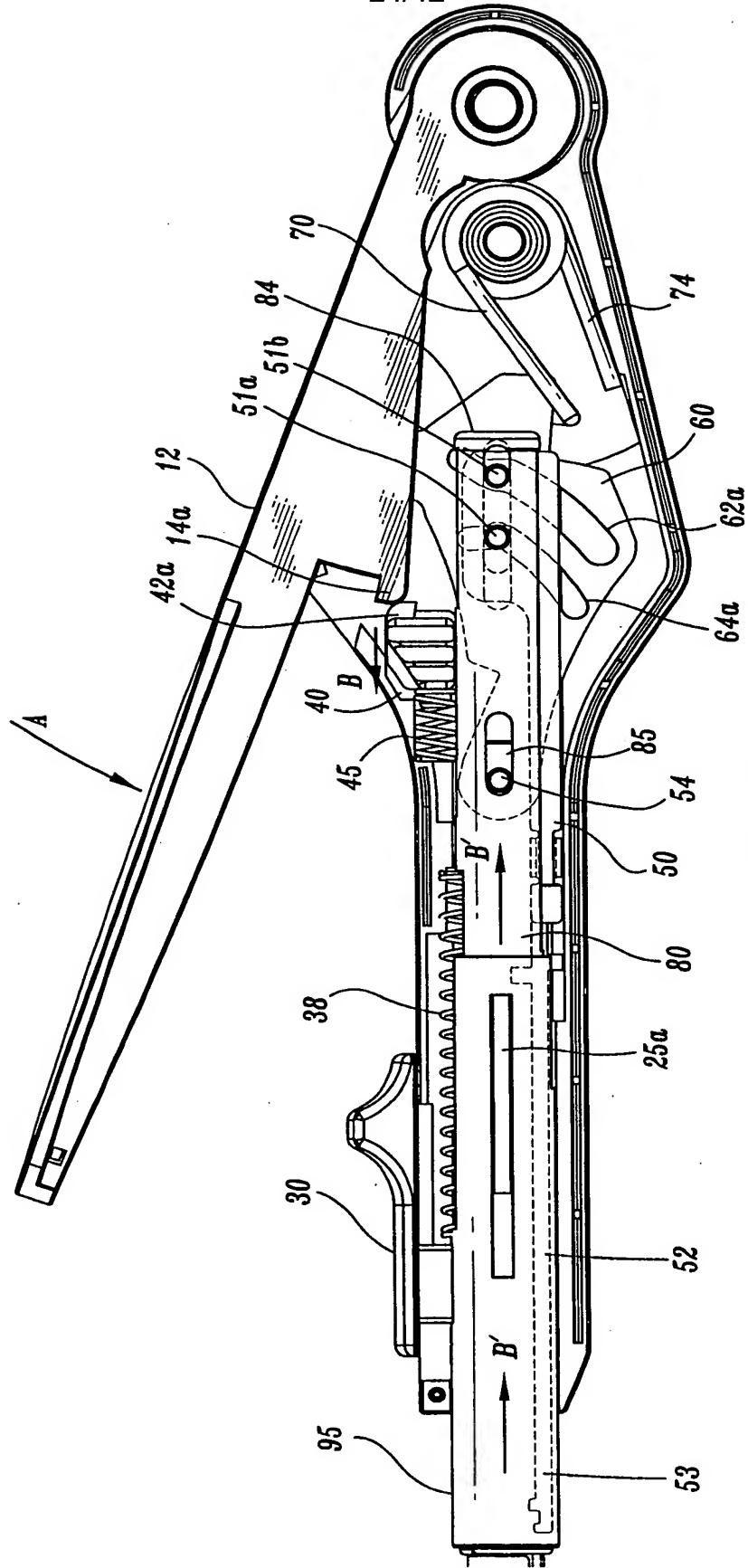

FIG. 21

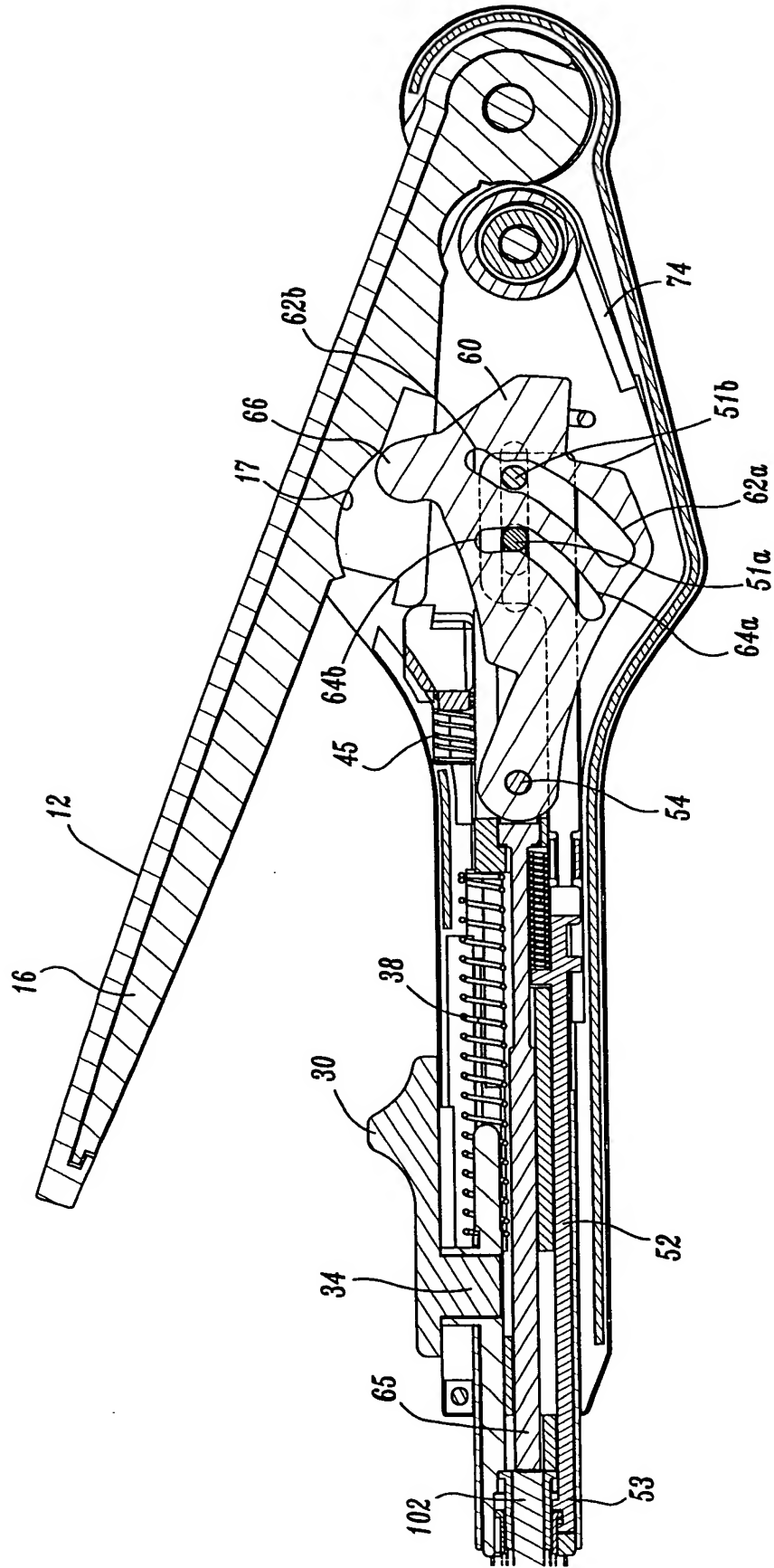

FIG. 21A

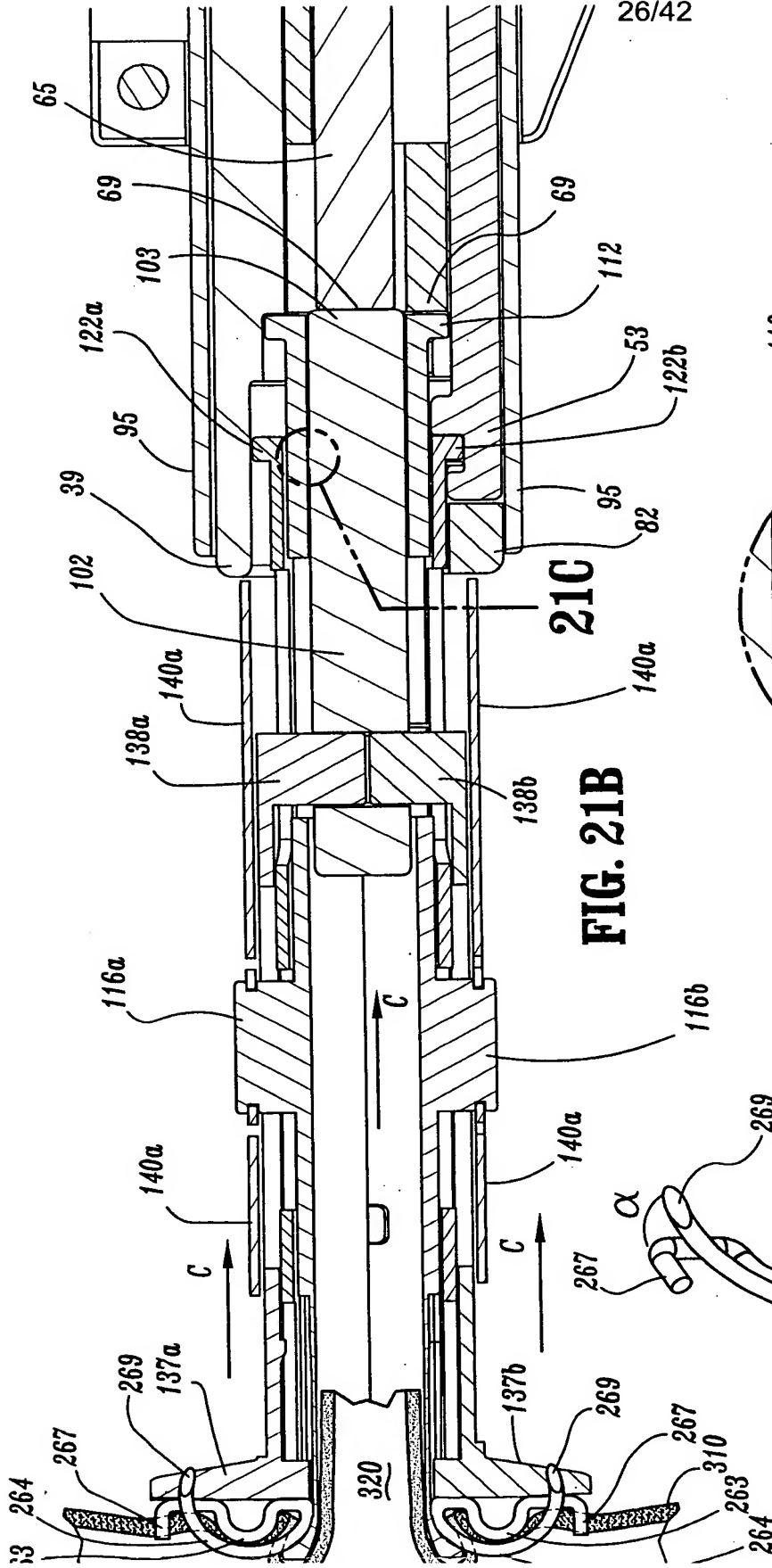

FIG. 21B

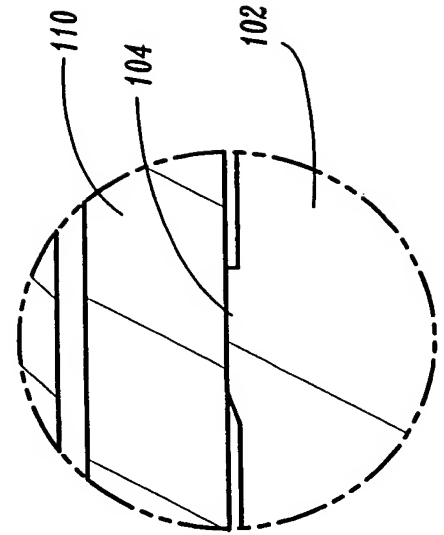

FIG. 21C



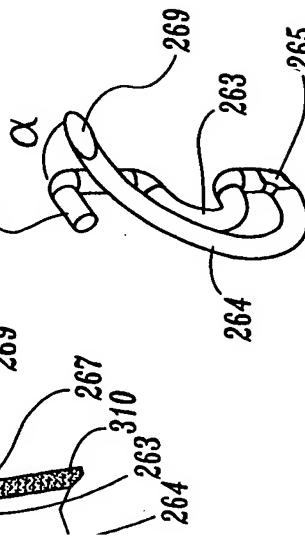

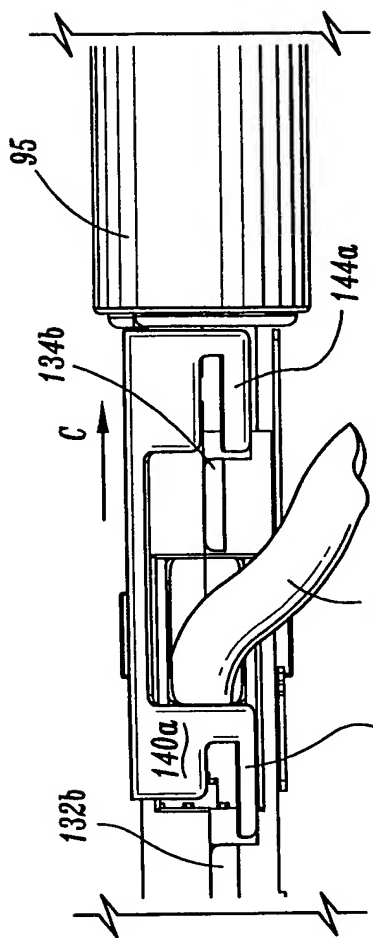

FIG. 21E

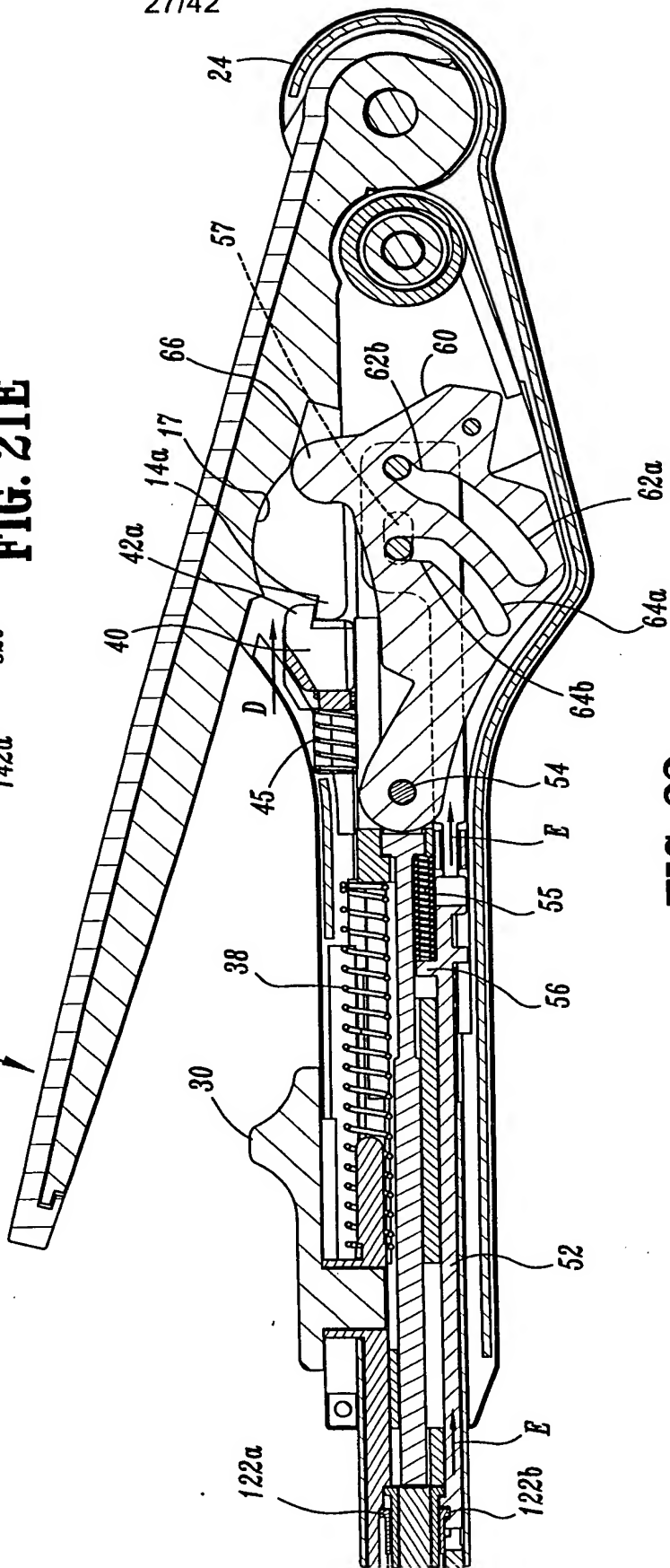

FIG. 22

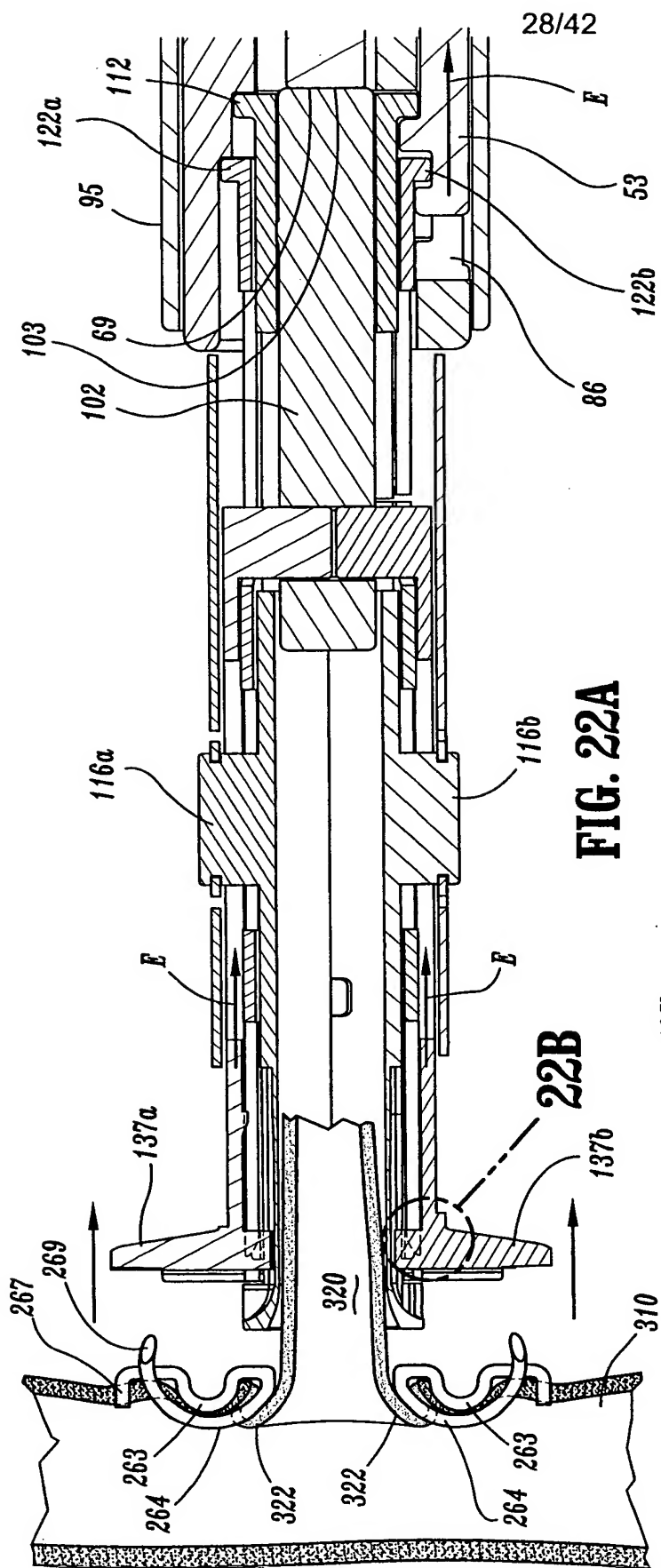

FIG. 22A

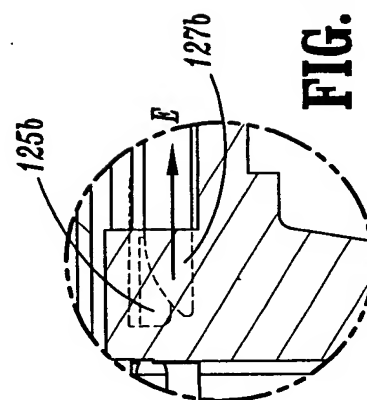

FIG. 22B

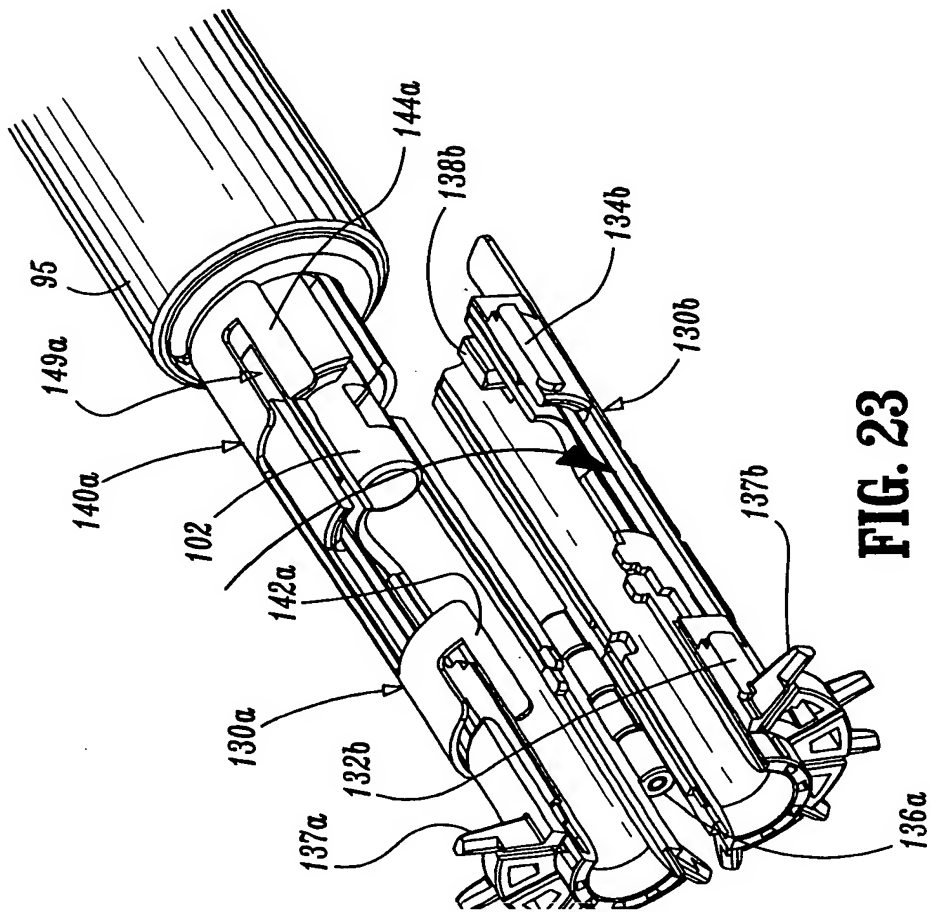

FIG. 23

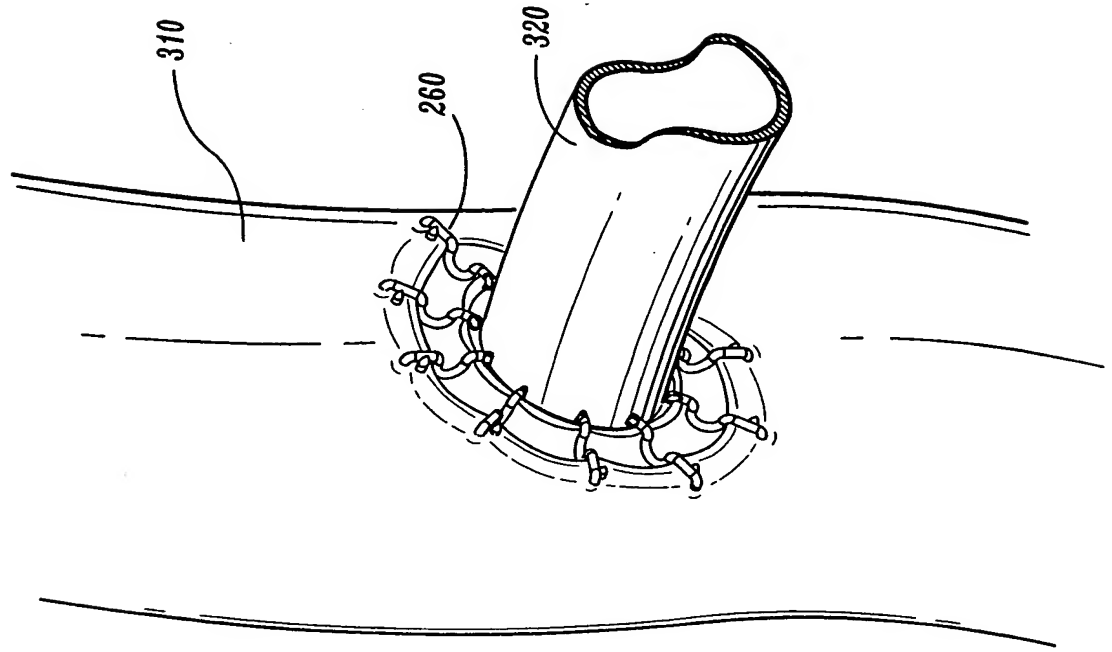

FIG. 24

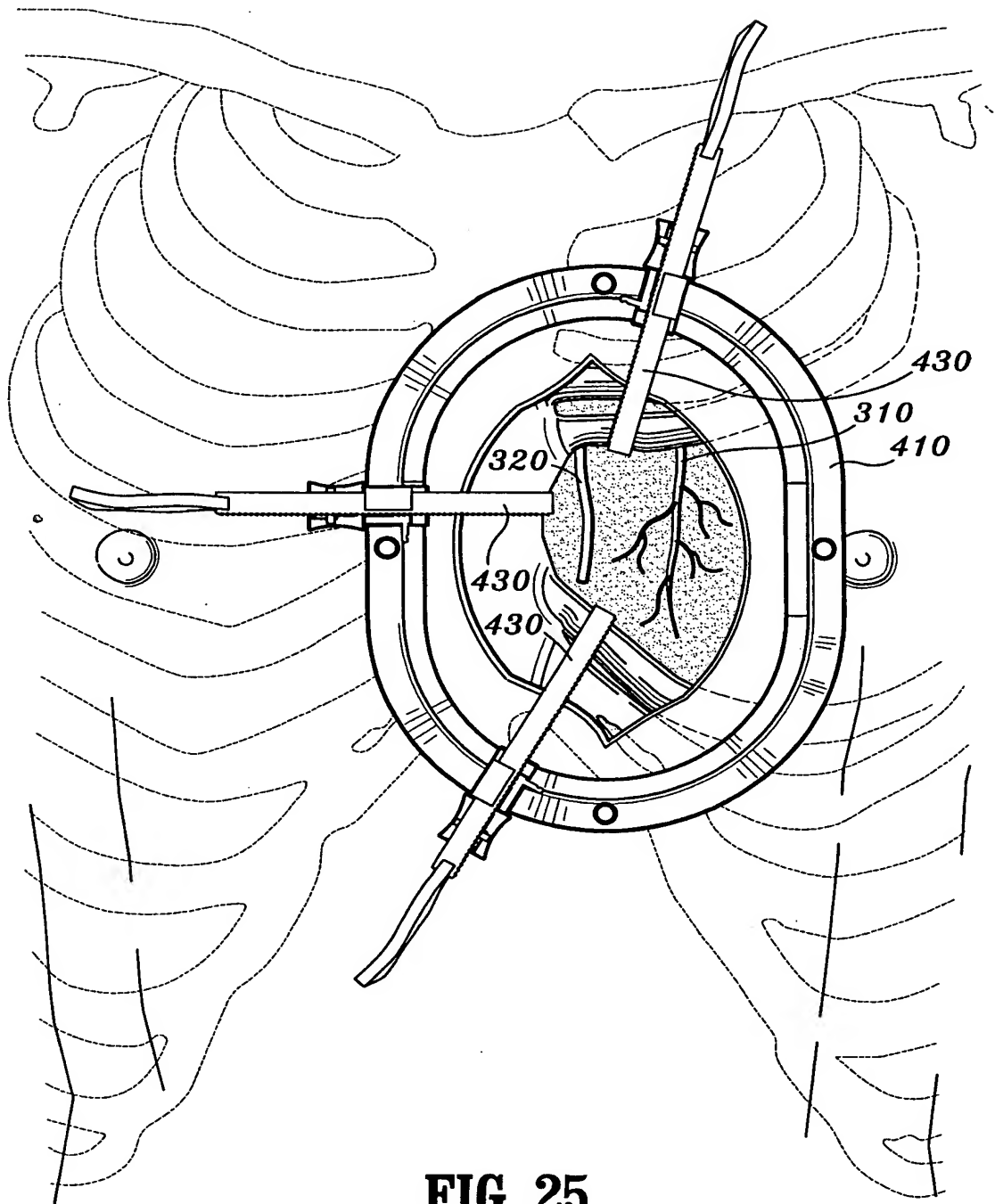

FIG. 25

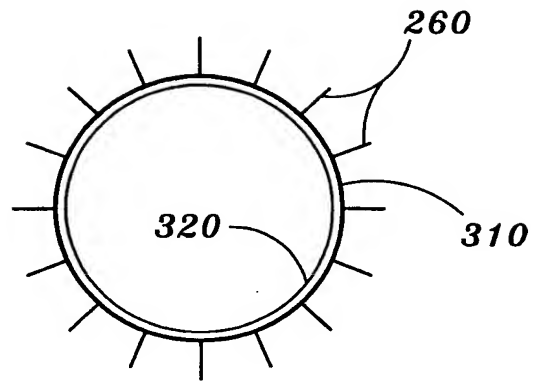

FIG. 26A

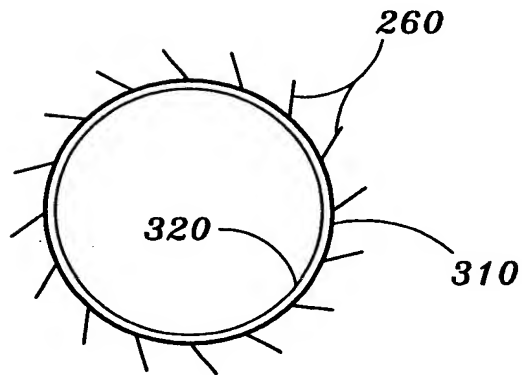

FIG. 26B

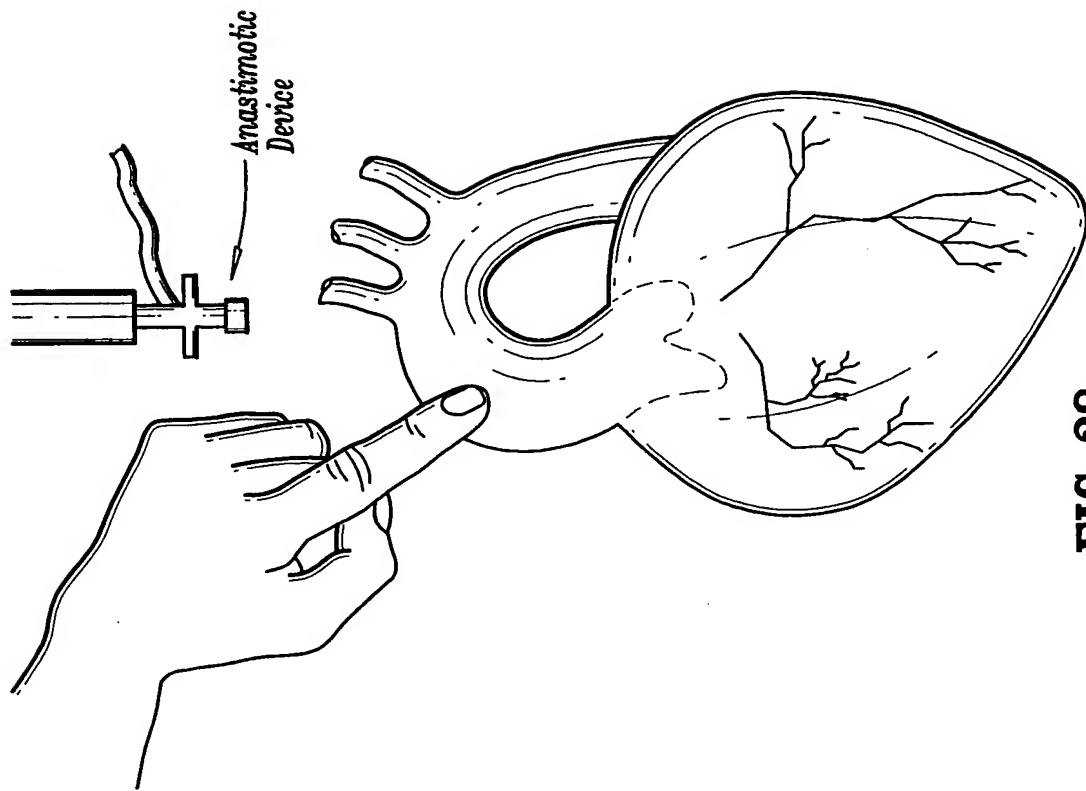

FIG. 28

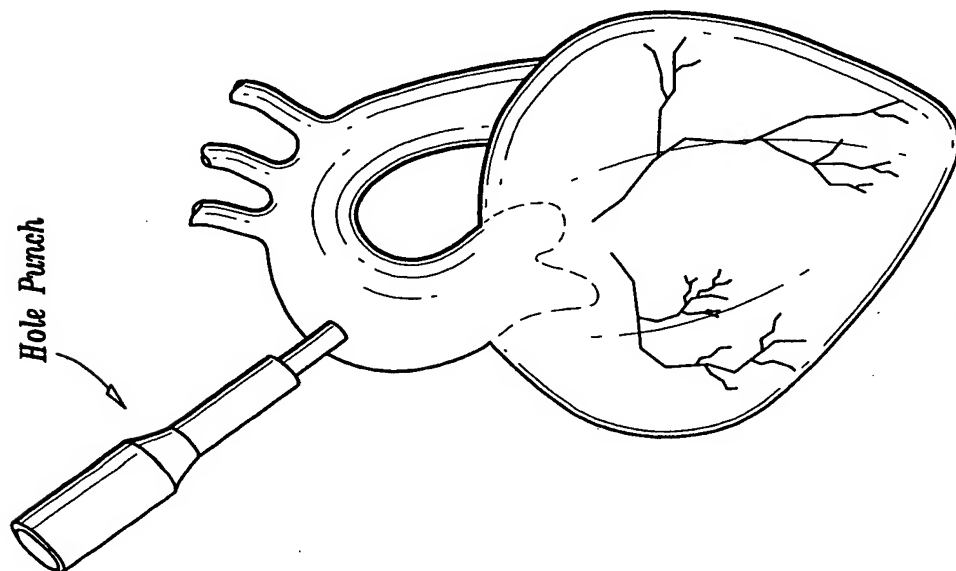

FIG. 27

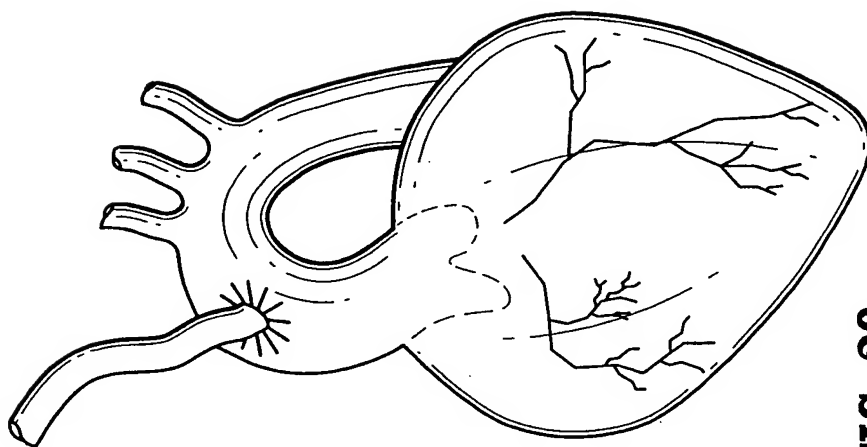

FIG. 30

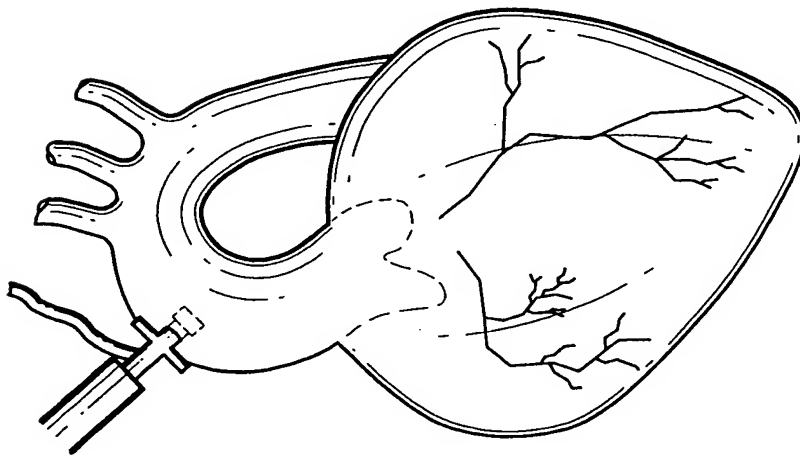

FIG. 29

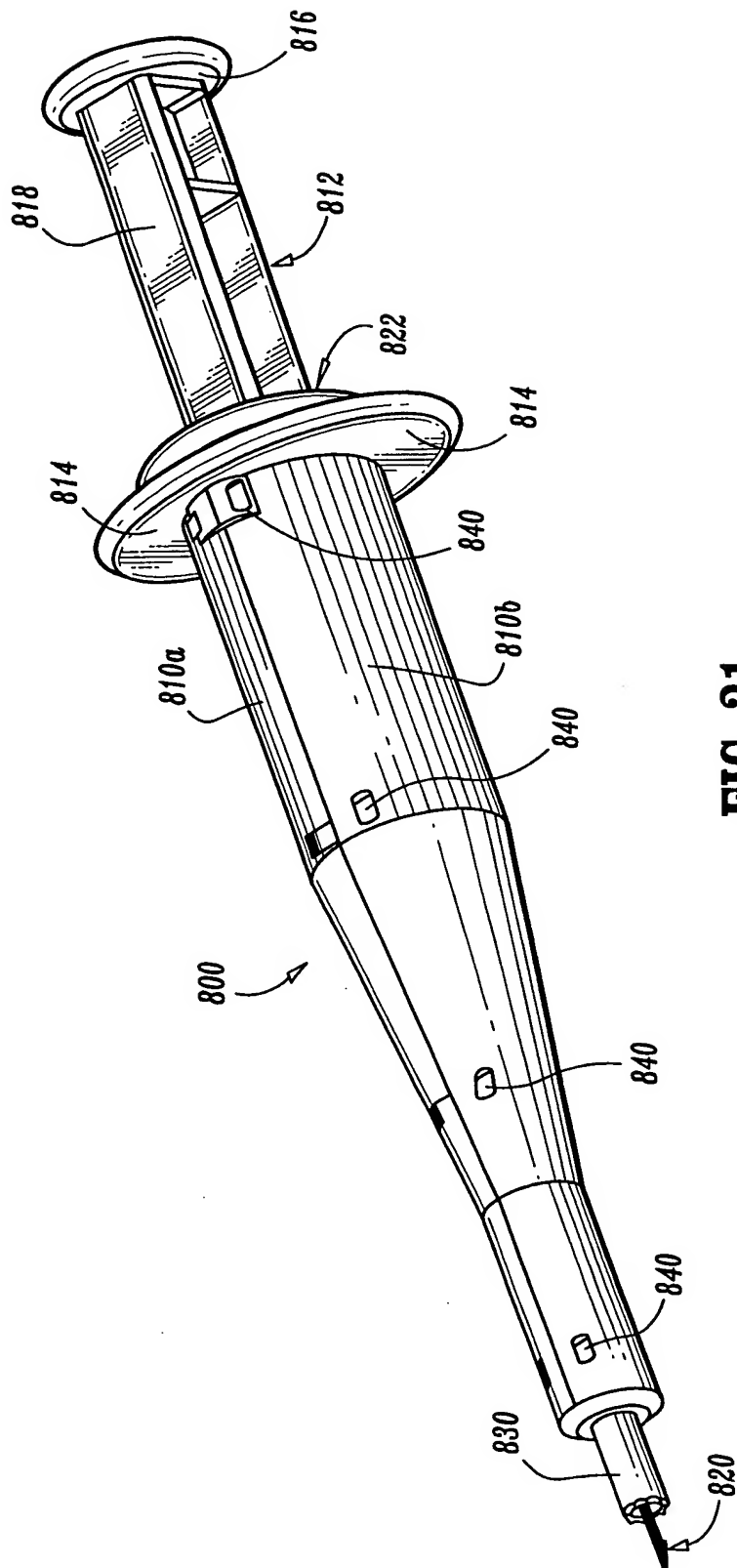

**FIG. 31**

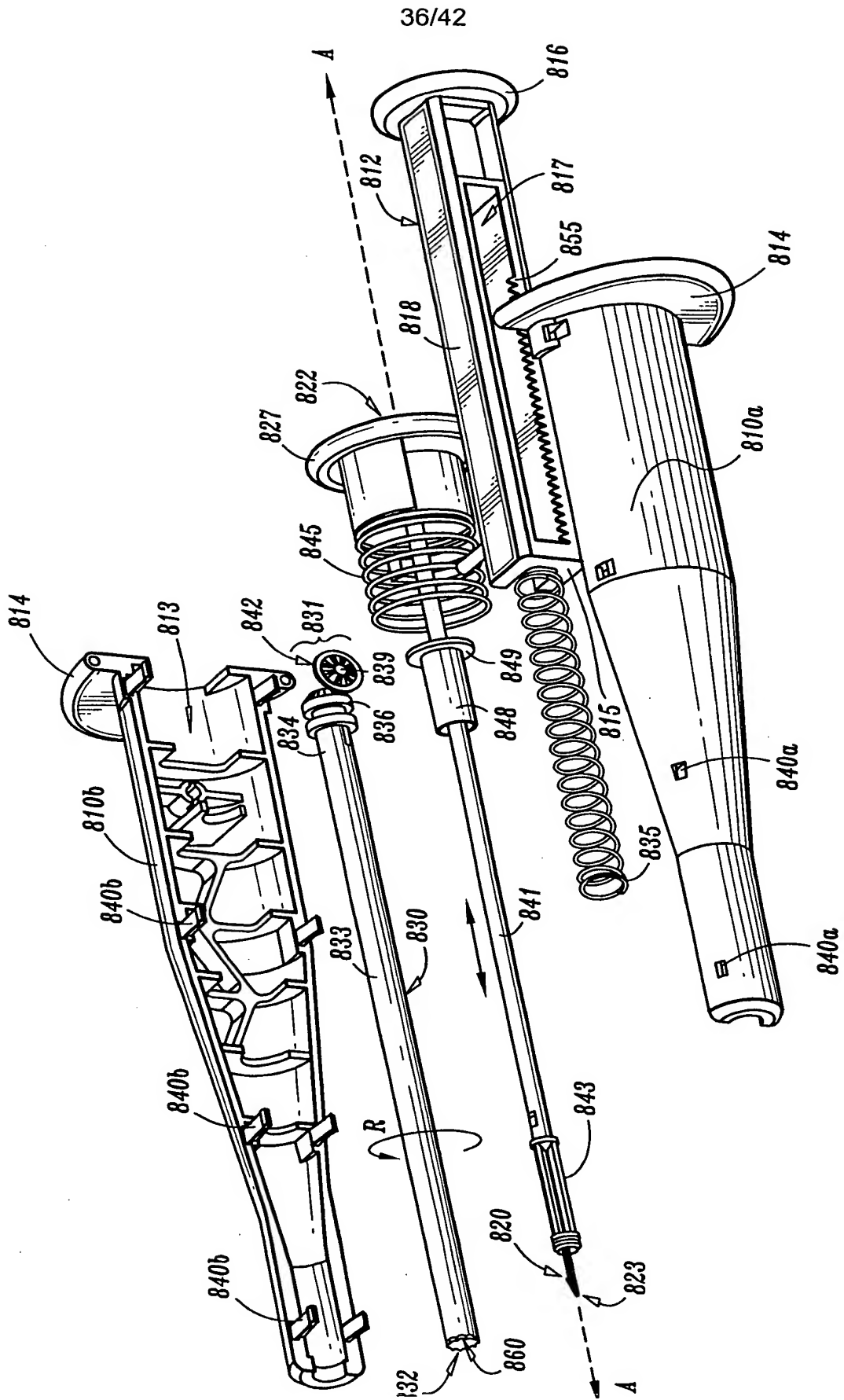

FIG. 32B

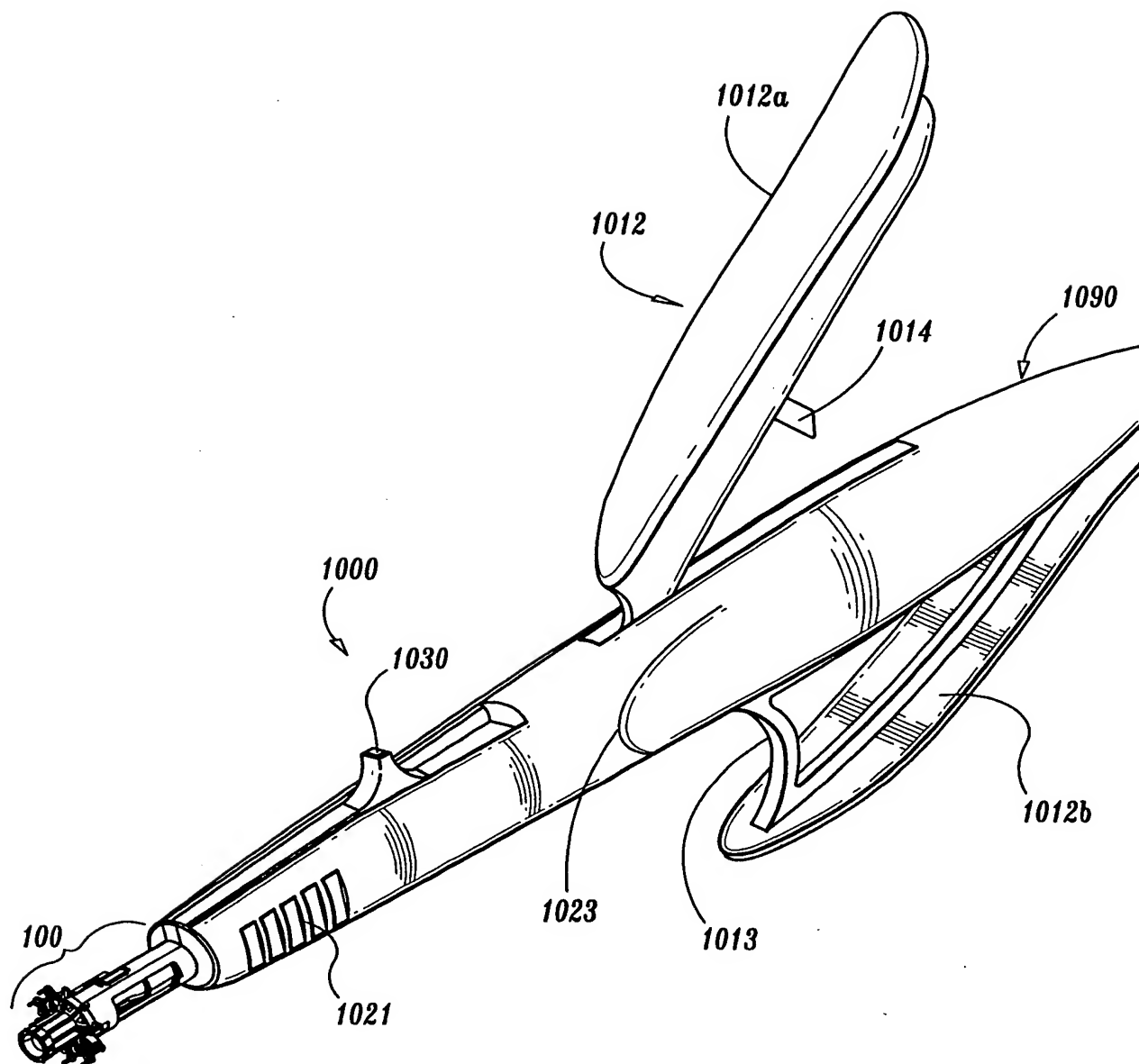

**FIG. 33**

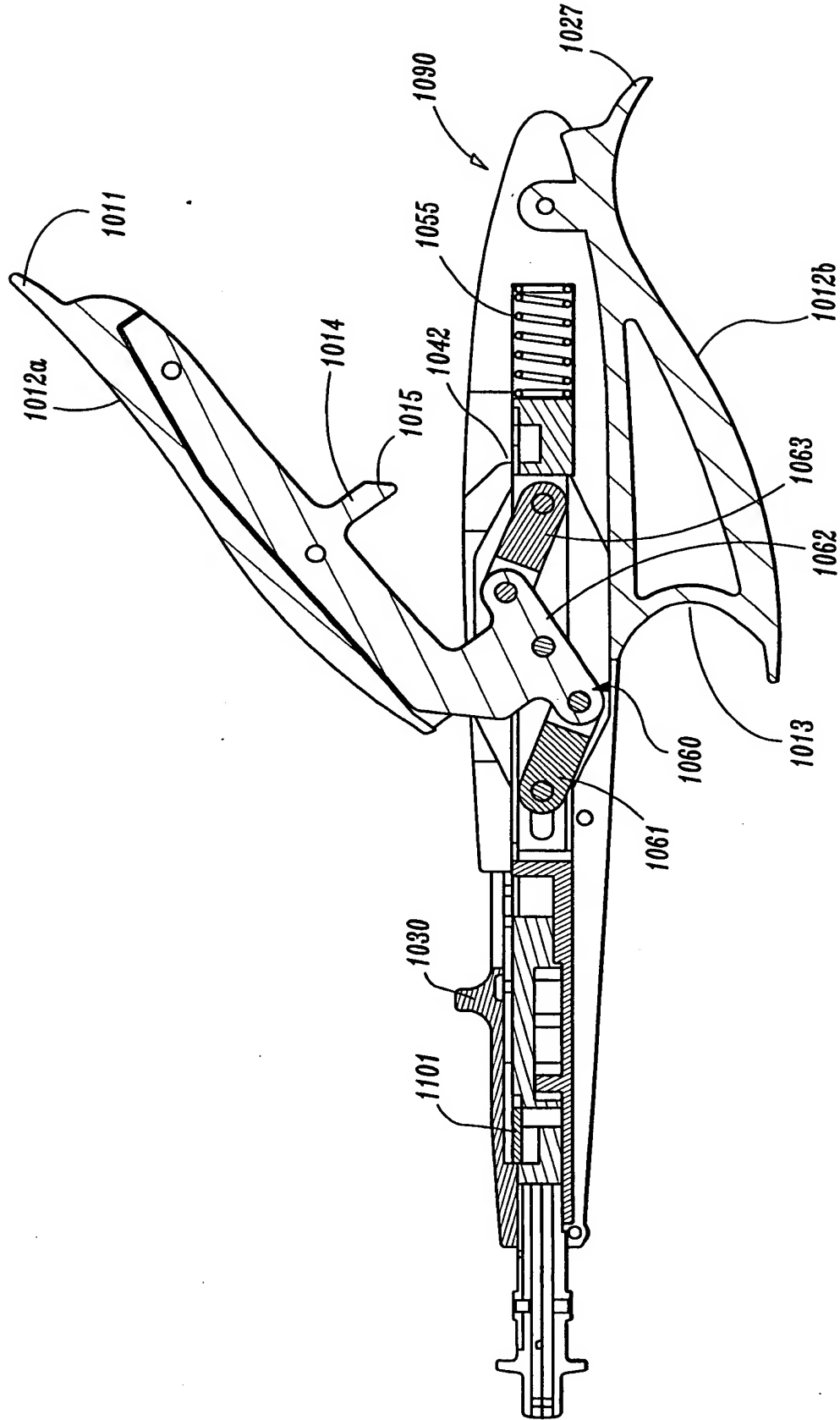

**FIG. 34**

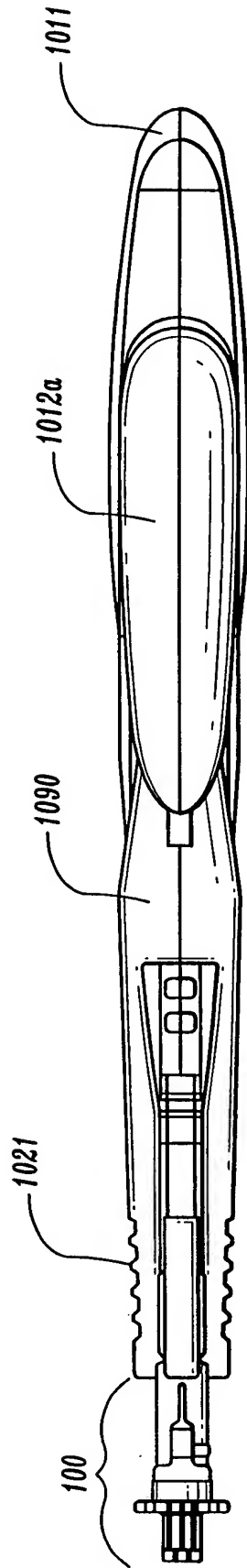

FIG. 35

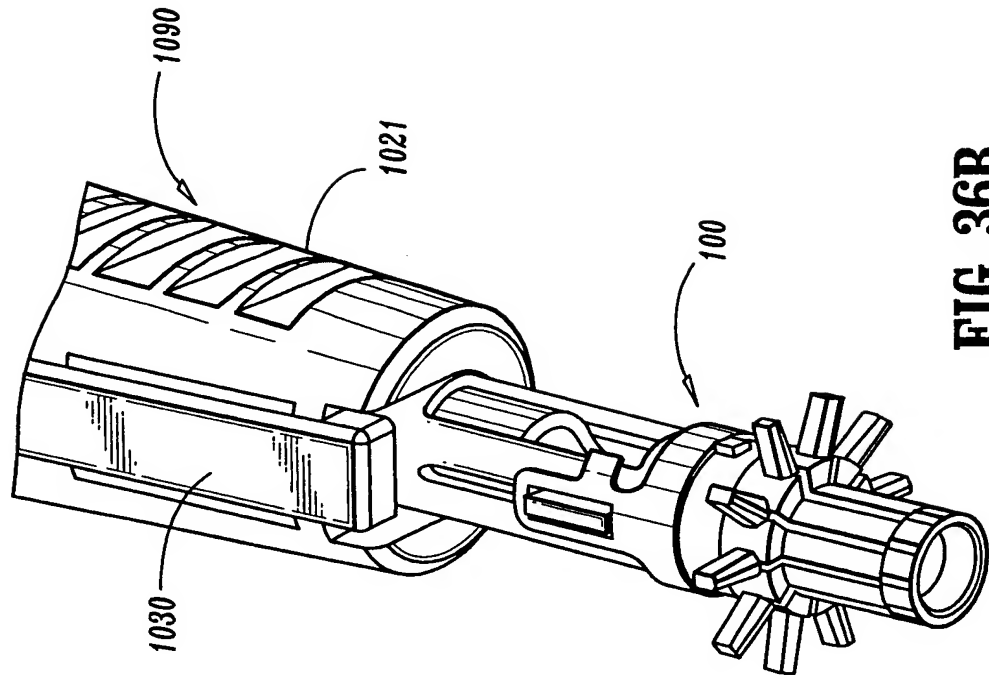

FIG. 36B

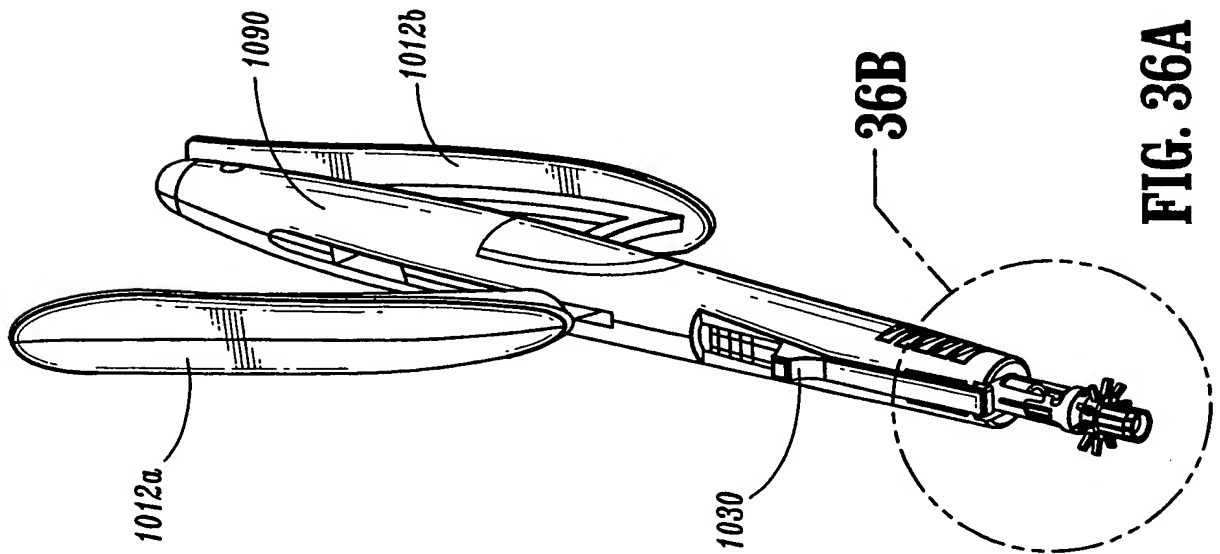

FIG. 36A



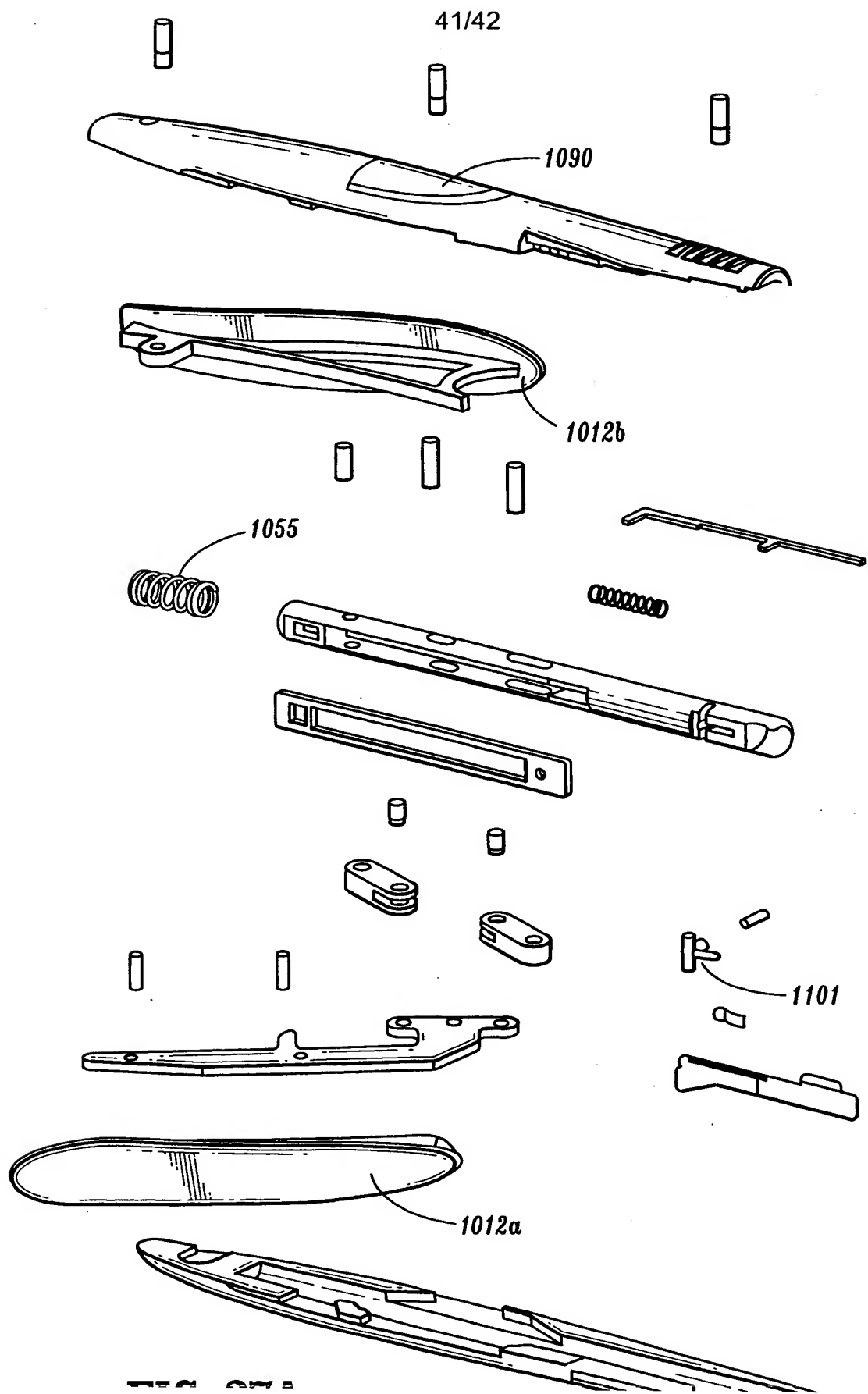

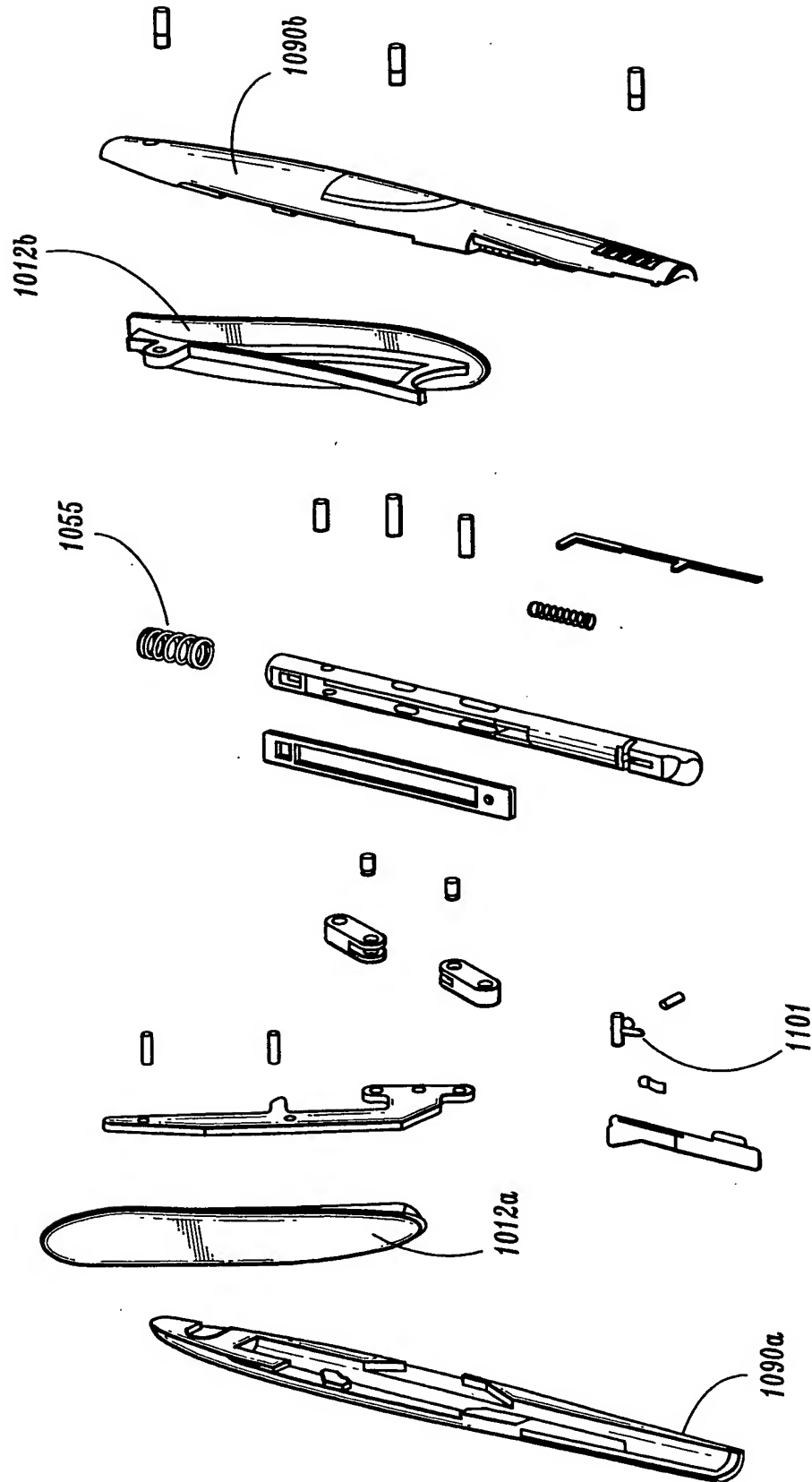

FIG. 37B